Insights into new-onset autoimmune diseases after COVID-19 vaccination

AUTOIMMUNITY REVIEWS

Ming Guo, Xiaoxiao Liu, Xiangmei Chen, Qinggang Li

PII: S1568-9972(23)00074-5

DOI: https://doi.org/10.1016/j.autrev.2023.103340

Reference: AUTREV 103340

To appear in: Autoimmunity Reviews

Received date: 24 March 2023

Accepted date: 13 April 2023

Please cite this article as: M. Guo, X. Liu, X. Chen, et al., Insights into new-onset autoimmune diseases after COVID-19 vaccination, *Autoimmunity Reviews* (2023), https://doi.org/10.1016/j.autrev.2023.103340

This is a PDF file of an article that has undergone enhancements after acceptance, such as the addition of a cover page and metadata, and formatting for readability, but it is not yet the definitive version of record. This version will undergo additional copyediting, typesetting and review before it is published in its final form, but we are providing this version to give early visibility of the article. Please note that, during the production process, errors may be discovered which could affect the content, and all legal disclaimers that apply to the journal pertain.

© 2023 Published by Elsevier B.V.

Insights into new-onset autoimmune diseases after

COVID-19 vaccination

Ming Guo^{1, 2}, Xiaoxiao Liu³, Xiangmei Chen³, Qinggang Li³

- 1. Hebei General Hosptial, Shijiazhuang, China
- 2. Hebei Medical University, Shijiazhuang, China.
- 3. Department of Nephrology, First Medical Center of Chinese PLA General Hospital, Nephrology Institute of the Chinese People's Liberation Army, State Key Laboratory of Kidney Diseases, National Clinical Research Center for Kidney Diseases, Beijing Key Laboratory of Kidney Disease Research, Beijing 100853, China.

Corresponding Author:

Qinggang Li, MD, Department of Nephrology, First Medical Cente: of Chinese PLA General Hospital, Nephrology Institute of the Chinese People's Liberation Arn y, State Key Laboratory of Kidney Diseases, National Clinical Research Center for Kidney L'seases, Beijing Key Laboratory of Kidney Disease Research, Beijing 100853, China. lqgbj3(1\cdot\)25.com.

Abstract

Coronavirus disease 2019 (COVID-19), caused by severe acute respiratory syndrome coronavirus

2 (SARS-CoV-2), has resulted in more than 670 million infections and almost 7 million deaths

globally. The emergence of numerous SARS-CoV-2 has heightened public concern regarding the

future course of the epidemic. Currently, the SARS-CoV-2 Omicron variant has rapidly become

globally dominant in the COVID-19 pandemic due to its high infectivity and immune evasion.

Consequently, vaccination implementation is critically significant. However, growing evidence

suggests that COVID-19 vaccination may cause new-onset au ommune diseases, including

autoimmune glomerulonephritis, autoimmune rheumatic diseares, and autoimmune hepatitis.

Nevertheless, the causal relationship between COVID-19 vaccines and these autoimmune diseases

remains to be demonstrated. In this review, we provide evidence that vaccination induces

autoimmunity and summarize possible mechanisms of action, such as molecular mimicry,

activation by bystanders, and adjuvants. Our objective is not to refute the importance of vaccines,

but to raise awareness about the potential risk of COVID-19 vaccination. In fact, we believe that

the benefits of vaccination far outweigh the passible risks and encourage people to get vaccinated.

Keywords: autoimmune disease ;CoYID-19; SARS-CoV-2; vaccines; vaccination

1 Introduction

Coronavirus disease 2019 (COVID-19) is caused by the severe acute respiratory syndrome coronavirus 2 (SARS-CoV-2). In March 2020, the World Health Organization declared COVID-19 a global pandemic[1]. As of 31 January 2023, the Johns Hopkins University Center for Systems Science and Engineering reported that the worldwide number of confirmed infections has exceeded 670 million worldwide, resulting in nearly 7 million deaths [2]. Since the outbreak began, national governments have adopted various strategies to manage the pandemic, including strict quarantine, complete lockdowns, and mask-wearing, which have effectively reduced the spread of SARS-CoV-2. However, given the traceon between infection control measures and socioeconomic development, the development and production of vaccines will now take precedence over other actions[3].

Vaccines are indispensable in preventing and cor roung over 20 life-threatening diseases, such as diphtheria, tetanus, pertussis, influenza and reasles[4]. Moreover, vaccines are critical tools in the fight against the COVID-19 'and emic. The World Health Organization reports that there are currently 176 vaccine candidates in Cinical development, including Protein subunit (PS), Viral Vector (non-replicating) (VV_{III}) DNA, Inactivated Virus (IV), RNA, Viral Vector (replicating) (VVr), Virus Like Particle (VLP), VVr + Antigen Presenting Cell (VVr + APC), Live Attenuated Virus (LAV), VV.r + Antigen Presenting Cell (VVnr + APC), and Bacterial antigen-spore expression vector (BacAg-SpV)[5]. Most vaccines developed researchers worldwich a currently administered by intramuscular (IM) injection. However, COVID-19 intranasal (") vaccines are being developed to provide protective mucosal immunity in addition to eliciting antibody-mediated and cell-mediated immunity [6]. Unfortunately, several SARS-CoV-2 variants have emerged globally, including Alpha (B.1.1.7)[7], Beta (B.1.351)[8], Gamma (P.1)[9], Delta(B.1.617.2)[10] and Omicron (B.1.1.529) [11], and others. Undoubtedly, the emergence of variants poses a huge challenge to vaccine development.

Although vaccination against COVID-19 has proven to be effective in reducing disease severity and mortality, some people are hesitant to get vaccinated due to concerns about side effects[12]. Recently, reports have emerged suggesting that COVID-19 vaccines may cause rare autoimmune diseases, including autoimmune glomerulonephritis[13], autoimmune rheumatic

diseases[14], and autoimmune hepatitis[15]. These adverse events have increased public skepticism about vaccination. However, the causal relationship between COVID-19 vaccination and these autoimmune phenomena needs further investigation. Previous studies have suggested that vaccines can trigger autoimmunity through mechanisms such as molecular mimicry, bystander activation, anti-idiotypic network, and epitope spreading[16]. Based on current evidence, we provide a summary of the rare autoimmune diseases that may be induced by COVID-19 vaccines and discuss possible underlying mechanisms.

2. Methods

This review aims to provide a comprehensive analysis of the mergence of rare autoimmune diseases following COVID-19 vaccination. A systematic Pul Moderarch was conducted to identify relevant literature on COVID-19 vaccination an inex-onset autoimmune phenomena published up to 1st February 2023. Inclusion criteria en ompassed case reports, case series, original articles, letters to the editor, and reviews. A diagonally, the references and related citations for the resulting articles were examined for potential inclusion. Search terms utilized included: "COVID-19 Vaccine", "SARS-CoV-2 "accine", "autoimmune diseases", "IgA glomerulonephritis", "membranous nephropathy" "membranous nephropathy", "lupus nephritis", "systemic lupus erythematosus", 'foca' segmental glomerulosclerosis", "ANCA-associated nephritis", "thrombotic microanglapathy", "autoimmune rheumatic diseases", "Rheumatoid arthritis", "antiphospholipia syndrome", "adult-onset Still's disease", "ANCA associated vasculitis", "giant celi "rterris", "Sjogren's syndrome", "Behcet disease", "autoimmune hepatitis", "type 1 diabetes mellitus", "autoimmune hemolytic anemia", "vaccine-induced immune thrombocytopenia and thrombosis", "myocarditis", "alopecia areata", "autoimmune thyroid diseases", "Guillain-barre syndrome", "molecular mimicry", "adjuvants", "Bystander Activation", "epitope diffusion", and "polyclonal activation".

3. Results

To facilitate comprehension, we organized our findings into distinct categories. Specifically, these categories comprise Immune-mediated nephropathy, autoimmune rheumatic diseases,

autoimmune hepatitis, type 1 diabetes mellitus, autoimmune hemolytic anemia, as well as additional autoimmune conditions.

3.1 Immune-mediated nephropathy

3.1.1 IgA nephropathy(IgAN)

IgA nephropathy (IgAN) is the most prevalent primary form of glomerulonephritis worldwide, and its clinical presentation ranges from asymptomatic microscopic hematuria to rapidly progressive glomerulonephritis[17]. Reports have emerged on the potential of COVID-19 vaccination to induce IgAN, as well as relapse of previously treat d cases. Among the published cases, 39 individuals experienced new-onset IgAN following vaccination, with a male predominance of 61.5% (24/39)[18–41]. (Table 1). The vast majora v of these cases (approximately 90%) involved mRNA vaccines, while only three were associated with Viral vector vaccines, and one with an inactivated vaccine. The mRNA vaccine's lipid vanoparticle formulation may activate CD4+ and CD8 T+ cells at a higher rate. In most instructes (14/39), patients reported experiencing symptoms within 1 to 2 days after receiving the amond dose, with gross hematuria being the most common initial symptom following vaccination (excluding cases with missing data), followed by albuminuria. Notably, the majority of the relatividuals had a history of microscopic hematuria or occult blood before vaccination and diveroped macroscopic hematuria shortly after receiving the vaccine. This suggests that the enviloped macroscopic hematuria as predisposing factor.

Among this group of parients, we also observed several noteworthy phenomena. For instance, Mokos et al. reported the first instance of IgAN in a renal transplant recipient following the administration of the adenovirus vector SARS-CoV-2 vaccine, which suggests a heightened possibility of adverse reactions in immunocompromised solid organ recipients[37]. Additionally, Nakatani et al. reported the first case of new-onset IgA vasculitis with IgAN soon after receiving the mRNA vaccine, which highlights the need for careful follow-up to prevent new glomerulonephritis in the presence of significant purpura following vaccination[41].

The majority of the reported cases recover spontaneously within a short period of time with conservative treatment, although some cases may necessitate steroids, immunosuppressants, and dialysis to achieve remission. Fortunately, patients who did not exhibit obvious symptoms before

vaccination or only had asymptomatic microscopic hematuria may be less likely to require additional treatment. Therefore, individuals in this group need not worry excessively about receiving the COVID-19 vaccine.

Table 1. Reported cases of de novo IgAN following COVID-19 vaccination

Authors	Ag e	se x	РМН	Timelin e of sympto m	Type of Vaccine	Begin of symptoms	Laboratory features	treatment	outco me
Abdel-Qa	12	M	N	<pre>onset <1 day</pre>	mRNA	GH;AKI;	Scr:1.77mg/dl;	steroid	R
der	14	171	-11	after	111111111	proteinuria	proteinuria :1.7	Sicroid	1
et al.				1st dose		1	g/l;		
							RBC: 1920/ul;		
							Renal biospy:		
Mohamed	50	M	seasonal	2 wk	mRNA	skin rash;	IgAN UPCR:1.1 g/day;	sterc	R
et al.	50		allergy	after	111111111	proteinuria	Renal biospy:	Store	
			2,	1st dose			IgAN		
							Skin biopsy:IgA		
Niel et al.	13	F	N	<1 day	mRNA	MH;asthenia;	vasculitis; SCr: 3.57 mg/dl	ste pid; HD	R
iviei et ai.	13	1.	11	after	IIIKNA	Muscle pain;	proteinuria:3.9 /1;	ste old, HD	K
				1st dose		fever	Renal bic v:		
							IgAN		
Okada et	17	F	AH	4 days	mRNA	GH;	SCr: 0.58 mg/1;	Conservative	CR
al.				after		proteinuria	Renal biosp:		
Fujita et	40	F	Occult	1st dose 9 days	mRNA	GH;Fever;	IgAN SCr: 0.5 mg/a.,		CR
al.	-0	•	blood	after 1st	шил	Chills;	RF .: 00/HPF;	TPE	CK
•				dose		shivering;	A B 3 g/dl;		
						back pain;	Ren. 1 biospy:		
						general	'7AN		
Yokote et	36	F	MH;RA	11 days	mRNA	malaise; GH	SCr: 0.9 mg/dl;	Steroid;	R
al.	30	1	Proteinuri	after	IIIKIYA	GII	UPCR: 15.6 g/g;	immunosuppress	K
			a;	1st			RBC:>100/HPF;R	ive	
				dose			enal biospy: IgAN		
	19	M	MH	18 h	mRNA	GH	SCr: 0.97 mg/dl;	RASi	R
				after 2nd dose			RBC: 50–99/HPF; UPCR: 1.5 g/g;		
				ziid dose			Renal biospy:		
							IgAN		
Andere	39	M	HTN	Immedia	mRN	Fever;GH	AKI;Renal biospy:	Steroid;	
gg				te after		flu-like	IgAN	immunosuppress	R
et al.	81	M	N	2nd dose after	m. VA	symptoms flu-like	Danal bicany	ive Steroid ;	R
	01	IVI	IN	2nd dose	III. A	symptoms	Renal biospy: IgAN	immunosuppress	K
				zna dose		Symptoms	-8 1	ive	
								plasmapheresis	
Klomjit	38	M	NA	2 w :	n RNA	UK	Scr:1.6mg/dL;	Conservative	NA
et al.				afte. 2nd dos			protein:0.32g/d; RBC:51-100/HPF;		
				Ziid dos.			Renal biospy:		
							IgAN		
	44	F	NA	2 wk	mRNA	UK	Scr:2.5mg/dL;	steroid	NR
				∠ WK			protein:14 g/d;		
				after			RBC:21-30 /HPF;		
				1st dose			ALB:3.7g/dl; Renal biospy:		
							IgAN		
	66	F		2 wk	mRNA	UK	Scr:1.5mg/dL;	steroid	R
			NA	2 WK			protein:1.2 g/d;		
				after			RBC:51 - 100 /HPF;		
				1st dose			ALB:4.1g/dl;		
							Renal biospy:		
							IgAN		
	62	M	NA	6 wk	mRNA	UK	Scr:2.2mg/dL	Conservative	R
				after 1st			protein:0.9 g/d		
				dose			RBC:31 - 40 /HPF ALB:4.2g/dl		
							Renal biospy:		
							IgAN		
Lo et al.	28	F	MH	3 h after	mRNA	GH	SCr: 72 µmol/L;	Conservative	CR
				2nd dose			UPCR:		
							320mg/mmol Renal biospy:		

Hanna et al.	17	M	N	<1 day after 2nd dose	mRNA	GH;AKI Proteinuria;	SCr: 1.78 mg/dl; ALB: 3.8 g/dl; Renal biospy:	steroid	R
Nihei et al.	28	F	GH; proteinuri a	7 days after 2nd dose	mRNA	GH; fever	IgAN RBC: >100/HPF; UPCR: 0.13 g/g; Renal biospy:	Conservative	R
Abramson et al.	30	M	N	1day after 2nd dose	mRNA	GH;proteinur ia	IgAN SCr: 1.02 mg/dl; UPCR: 0.8 g/g; RBC: >30/HPF; Renal biospy:	RASi	PR
Tan et al.	41	F	GDM	1day after 2nd dose	mRNA	Headache; GH generalized myalgia	IgAN RBC: >200 ; UPCR: 7.58g/g; SCr:541mmol/L; Renal biospy:	steroid; immunosuppress ive	NA
	60	F	N	1day after 2nd dose	mRNA	GH	IgAN RBC: >200 ll; UPCR: 2.03 g/g; SCr:153mmol/L; Renal biospy:	steroid;TPE Immunosuppres sive	NA
Park et al.	50	M	HTN	1day after 2nd	mRNA	NA	IgAN SCr: 1.54 mg/dl; Renal biospy:	RA	PR
	22	F	N	dose 2day after 2nd dose	mRNA	NA	IgAN SCr: 0.8mg/dl; Renal biospy: IgAN	(onservative	R
	39	F	N	2day after 2nd dose	mRNA	NA	SCr: 0.8 mg/d ¹ , Renal bic y: IgAN	Co aservative	R
	67	M	HTN	1mo after 2nd dose	mRNA	NA	SCr: 2.90 ng/c ; Renal biosp : IgAN	steroid;	PR
Lim et al.	42	F	N	1day after 2nd dose	mRNA	GH; proteinuria	SCr: 0.4 mg/s'; UT . 7 g/d; R na' biospy:	RASi	PR
Uchiyama et al.	15	M	МН	1day after 2nd dose	mRNA	GH;Fever; myalgia	SCr: 0.97 mg/dl; nu rerous RBC; Renal biospy: IgAN	Conservative	R
	18	M	МН	2 day after 2nd dose	mRNA	GH	SCr: 0.82 mg/dl; numerous RBC; Renal biospy: IgAN	Conservative	R
Kudose et al.	50	F	HTN; Obesity; APS	2 day after 2nd dose	mRNA	ger aral zed	SCr: 1.7 mg/dl; UPCR: 2 g/g, RBC: >50/HPF Renal biospy:	Conservative	R
	19	M	МН	2 day after 2nd dose	mRı 1	GH	IgAN SCr: 1.2 mg/dl; numerous RBC Renal biospy:	Conservative	R
Horino et al.	17	M	МН	2 dar after 2r 1	mkinA	fever;GH headache	IgAN SCr: 0.70 mg/dl; RBC: >100/HPF; Renal biospy:	Tonsillectomy; steroid	PR
Srinivasan et al.	35	M	Nephrolithia sis UC	2 day after 1 dose	mRNA	GH;foamy urine	IgAN SCr: 1.3 mg/dl; UPCR: 0.656 g/g Renal biospy:	immunosuppress ive	PR
Morisawa et al.	16	M	АН	2 day after 2nd dose	mRNA	Fever ; GH	IgAN SCr: 1.1 mg/dl; UPCR:0.28 g/g Renal biospy:	Steroid; immunosuppress ive	R
	13	F	АН	2 day after 2nd dose	mRNA	Fever; GH	IgAN SCr: 0.54 mg/dl; UPCR: 1.99 g/g; Renal biospy:	Conservation	R
Alonso et al.	30	M	MPGN type 1; CKD;KT	34 day after 2nd dose	mRNA	NA	IgAN SCr: 1.65 mg/dl; hematuria: 150/ml; Renal biospy: IgAN	Steroid	NR
Mokos et al.	73	M	HTN; KT ;AAN	5 wk after 2nd dose	Viral vector	lower leg edema	SCr: 1.67 mg/dl ;UTP: 1.4 g/d, RBC: 3–5/HPF Renal biospy:	RASi	NR
Fenoglio et al.	74	M	UK	6 wk after 1st dose	Viral vector	RF;NS	IgAN Renal biospy: IgAN	Steroid ; hemodialysis	NA

	79	M	UK	61 days after 1st	Viral vector	RF;NS	Renal biospy: IgAN	Steroid; immunosuppress	NA	F, female;
Chen et al.	55	M	N	dose <1day	mRNA	AKI;general	Scr: 1.94 mg/dl;	ive Conservation	NR	M, male;
2				after 1st dose		malaise abnormal	UTP:11.57 g; Renal biospy:			IgAN,
				1st dosc		liver	IgAN			IgA
						function; nausea;vomit ing				nephropat
Ran et al.	58	M	N	2 days after 1st	inactivat ed	GH;dizziness	Scr: 7.45 mg/dL; RBC:>100/HPF;	Steroid;dialysis	NA	hy; F,
				dose	eu	generalized	UTP:3.79g; Renal			female;
						body aches; lower limb	biospy: IgAN			M, male;
Nakatani	47	M	HTN	19 days	mRNA	edema purpuric	Proteinuria:3 + ;	Steroid	PR	HTP,
et al.				after 1st dose		eruption	occult blood :3 + Skin biopsy:IgA			hypertens
							vasculitis Renal biospy: IgAN			ion; MH,
										microsco

pic hematuria; AH, asymptomatic hematuria; GH, gross hematuria; AK, acute kidney injury; CKD, Chronic Kidney Disease; NS, nephrotic syndrome; RF, renal failure; KT, ridney transplantation; AAN, aristolochic acid nephropath; APS, antiphospholipid syndrome; DC, utcerative colitis; MPGN type 1; membranous proliferative glomerulonephritis type 1; RF; neu, oid arthritis; GDM, gestational diabetes mellitus; Scr, Serum creatinine; ALB, serum alburrin; CBC, red blood cell; UTP,24-hurine protein; UPCR, urine protein-to-creatinine ratio; HD, hemouralvers; RASi, renin-angiotensin-aldosterone system inhibition; TPE, Therapeutic plasma exchange: N, none; CR, complete remission; PR, partial remission; NA, non-applicable; NR, no response; R, r soor se.

3.1.2 membranous nephropathy(MN)

Membranous nephropathy (MN) is a g' merular disease characterized by the thickening of the glomerular capillary walls and accounts for approximately 30% of cases of nephrotic syndrome in adults[42]. This review identified 18 cases of de novo MN after COVID-19 vaccination [13,25,43–53](Table 2), with a male-to-female ratio of 17:5. The first reported case of new-onset MN following COV12-19 vaccination was by Gueguen et al[46]. Of these 18 cases, 14 cases (9 after the second dose) occurred following mRNA vaccines, 3 cases after viral vector vaccines, and 1 case after the first dose of the inactivated vaccine. Interestingly, mRNA vaccines appear to induce new-onset MN more frequently than viral vector vaccines and inactivated vaccines, which may be attributed to the higher immunogenicity of mRNA[54]. Most patients did not have a history of autoimmune or other glomerulonephritis and only developed nephrotic syndrome after vaccination. Immunotherapy was administered to all cases (except for those without a stated treatment regimen or effect), leading to clinical remission. M-type phospholipase A2 receptor (PLA2R) is a major target antigen involved in idiopathic membranous nephropathy in adults[55]. Of the patients in this group, three were PLA2R antibody-positive, suggesting a possible loss of tolerance to PLAR2 antigen following COVID-19 vaccination[47,48,50].

However, further studies are needed to elucidate the underlying mechanisms of COVID-19 vaccination and new-onset MN.

Table 2. Reported cases of de novo MN after COVID-19 vaccination

Authors	Ag e	se x	РМН	Timeli ne of sympto m	Type of Vaccine	Begin of symptoms	Laboratory features	treatment	outco me
Fenoglio	82	M	N	onset	mRNA	NS	Renal biocove MM	ritus ob	NA
renogno et al.	82	IVI	IN	after 2nd dose	IIIKINA	CAL	Renal biospy: MN	rituxab	NA
	67	F	N	after 2nd dose	mRNA	NS	Renal biospy: MN	r. uxima	NA
	82	F	N	after 2nd dose	mRNA	NS	Renal biospy: MN	Ste oid	NA
Caza et al.	54	M	NA	1 days after 2nd	mRNA	NS	Scr:1.3; Proteina. ?+ ALB:3.4 ;Herr 'uria:p) sitive	Steroid; Rituximab	NR
	68	M	NA	dose 4 wk after 1 st	Viral vector	NS;AKI; CKD	Renal biospy: ' .N Scr:3.3; P remuria:0.6 ALB:3. ;; P en 1 biospy: MN	diuretic	NR
	47	M	NA	dose 6 days after 2 nd dose	mRNA	NS	A' B:2.3; J'ematuria:positive and biospy: MN	N	PR
Thammathi wat et al.	53	M	N	1 wk after 1st dose	inactivat ed	intermitten t lowe extra mity e tem 1, toa 1y	Sci. 1.5 mg/dL;Proteinuria:3+ RBC:2+; ALB :2.3 g/dL; UPCR:13.4 g/g;	Steroid; immunosuppres sive	CR
Da et al.	70	M	N	1 wk after 1st dose	mRNA	gene. lize	Renal biospy: MN ALB: 1.7g/L; Scr:1.29mg/dL; cholesterol: 9.24mmol/ L;	Irbesartan; diuretic; warfarin	NR
Klomjit et al.	50	F	NA	4 wk after 2nd	n`NA	Joint pain proteinuria	Renal biospy: MN Scr:0.7mg/dL; protein:6.5 g/d RBC:3-10 /HPF;ALB:3.5g/dl	Conservative	R
Gueguen et al.	76	M	HTP; UV-treated cutaneous mycosis fungoid	4days after 1st dose	mRNA	edema	ALB: 1.6g/L Scr:0.86mg/dL	rituximab	PR
Rashid et al.	56	M	HTP	1 month after 1st dose	mRNA	Fatigue; exertional dyspnea; lower urinary tract symptoms	Scr:13.96mg/dL ALB: 2.2g/L Hematuria:2+ Renal biopsy : MN with positive PLA2R	Rituximab; HD	R
Psyllaki et al.	68	M	N	1 wk after 1st dose	mRNA	lower extremitie s edema	ALB: 2.9g/L eGFR 70 mL/min/1.73 m2 Renal biopsy: MN with positive	Rituximab	PR
Chavarot et al.	66	M	HTP;Left nephrecto my;	8 wk after 2nd dose	mRNA	NA	PLA2R Scr:1.36mg/dL immunohistochemistry: MN	Conservative	NA
Paxton et al.	22	M	eczema epilepsy	1 month after 2nd dose	mRNA	lower limb oedema lethargy	Scr:0.72mg/dL;ALB: 8g/L Proteinuria: 7 g/d UPCR:700.4 mg/mmol Renal biopsy: MN with positive PLA2R	Rituximab	PR
Saigal et al.	32	M	NA	2 wk after dose	Viral vector	NS	NA	Steroid; cyclophosphami de	PR
	47	M	NA	11 days after dose	Viral vector	Isolated proteinu ria	NA	RASi	CR
Fornara et al.	52	F	NA	49 days after	mRNA	NA	Scr:0.6mg/dL	RASi	stable

				dose						F, female;
GARG et al.	50	F	N	5 wk after 2nd dose	mRNA	edema; proteinuria	Proteinuria:8,720 mg/g; Rena biopsy:MN (NELL-1 positive)	conservative	R	M, male;mem
										branous

nephropathy,MN ;HTP, hypertension; AKI, acute kidney injury; CKD, Chronic Kidney Disease; NS, nephrotic syndrome;Scr, Serum creatinine; ALB, serum albumin; RBC, red blood cell; UTP,24-hurine protein;UPCR,urine protein-to-creatinine ratio; HD, hemodialysis; RASi, renin-angiotensin-aldosterone system inhibition;N,none; CR, complete remission; PR, partial remission; NA, non-applicable; NR, no response;R, response.

3.1.3 Lupus nephritis (LN)

Systemic lupus erythematosus (SLE) is an autoimmune disease with a range of variable features, yet its pathogenesis and precise mechanism remain unclear. L. rus nephritis (LN), one of the most severe organ complications of SLE, is a form of glomeru. Phritis that is histologically classified into six distinct classes[56]. To date, at least 12 ca. of new-onset SLE induced by COVID-19 vaccination have been reported in the litera ure, of which two were male and the rest were female [57–68] (Table 3). Most cases developed two to three weeks after vaccination (Table 3). Although the exact evidence to elucidate the eladinaship between SLE and COVID-19 vaccine is not available, there are some potential mechanisms between COVID-19 vaccination and SLE, including molecular mimicry[69], type 1 interferons and inflammatory mediators production via stimulation of toll-like receptors(T.R. 70] and vaccine adjuvants triggering autoimmune events[71], among others. Previous studies have reported flares of SLE triggered by other vaccines such as hepatitis-B, and Hi V[72,73]. Therefore, the possibility of a similar effect cannot be denied.

To date, only three cases of new-onset LN following COVID-19 vaccination have been reported[74–76](Table 4), with two cases following viral vector vaccination and one case following mRNA vaccination. The age range of the cases varied widely (14 to 60 years), and initial symptoms were diverse. Nevertheless, the serological profiles were generally similar, showing elevated ANA titers, positive anti-dsDNA antibody, and low complement levels. All three patients received immunosuppressive therapy, resulting in varying degrees of remission.

While these findings suggest that the COVID-19 vaccine may trigger the onset of LN in susceptible populations, a definitive cause-effect relationship between COVID-19 vaccination and LN has not yet been established.

Author	Age	Gender	РМН	Timeline of symptom onset	Type of Vaccine	Scoring of SLE	Serology profile	Diagnose
Patil	22	F	infective jaundice (non-B)	2 wk after 1st dose	Viral vector	22	ANA,anti-dsDNA	SLE with anemia of chronic diseases
Nune	24	M	N N	2 wk after 2nd dose	mRNA	21	ANA,anti-dsDNA ,low C3 and C4	SLE withn ecrotizing lymphadenitis
Hidaka	3 5	F	Bronchial asthma, Vogt– Koyanagi– Harada	few days after 1st and 2nd dose	mRNA	20	ANA ,low C3 and C4	SLE with Evans syndrome

Table 3. Reported cases of SLE after CO VID-19 vaccination

F, female; M, male; AN.\^,anti-nuclear antibody; anti-dsDNA,antibody recognizing double-strandded DNA; anti-SSA,anti-S_{Je},en syndrome A antibody; anti-SSB,anti-Sjgren syndrome B antibody; anti-RNP,anti-ribonuclear protein antibody;anti-Sm,anti-Smith antibody; anti-Rib-P, anti-ribosomal P protein antibody; C3, complement 3; C4,complement 4; SLE, systemic lupus Erythematosus; AA,alopecia areata;APS, antiphospholipid syndrome; PMH, past medical history. Scoring of SLE is based on the 2019 American College of Rheumatology/European League Against Rheumatism (ACR/EULAR) classification criteria.

			disease, Hashimoto disease					
Gamonal	27	F	N	3 wk after 2nd dose	Viral vector	21	ANA, anti-dsDNA, anti-Sm, anti-SSA, low C3 and C4	SLE with AA
Rios	42	F	three pregnancies with two spontan- eous abortions	2 wk after 1st dose	mRNA	18	ANA,anti-dsDNA, low C4	SLE with secondary APS
Wang	37	F	N	2 wk after 1st dose	Viral vector	12	ANA, anti-dsDNA, low C3	SLE with acrocyanosis
Mousa	22	F	N	1 wk after 1st dose	mRNA	25	ANA, anti-dsDNA, low C3 and C4	SLE with acute pancreatitis vasculitic rash
Raviv	24	M	N	2 days after 1st dose	mRNA	21	ANA,anti-Rib-P, anti-chromatin (nucleosomal), low C3	SLE
Báez	27	F	type 1 diabetes mellitus	2 wk after 2nd dose	mRNA	19	ANA,anti-SSA,anti-SSB, anti-dsDNA,low C4	SLE
Lemoine	68	M	N	2 days after 1st dose	mRNA	12	ANA, ar dsDNA, p-ANCA ith anti-1 .PO recificity	SLE
Khanna	18	F	autism	1 wk after 1st dose	mRNA	19	Al A,anti RNP, a sm ,low C3 and C4	SLE
Ghang	20	F	N	10 days after 1st dose	mRNA	14	A.A., anti-SSA, anti-SSB	SLE

Table4. Reported cases of LN after COVID-19 vaccination

F, female; M, male; ANA,anti-nuclear antibody; anti-ds? NA,a.ıtibody recognizing double-strandded DNA; anti-RNP,anti-ribonuclear protein antibody; anti-Smith antibody; N,none; NA, non-applicable; R, response.

3.1.4 Focal segmental glomeruloscler sis (FSGS)

Focal segmental glomeruloscleros. (FSGS) is a heterogenous syndrome that arises from podocyte injury caused by various feeters, and it represents a major cause of kidney disease worldwide[77]. Recently, five cases of de novo FSGS after COVID-19 vaccination have been reported[13,78–81](table5), who four of the cases following mRNA vaccine and one following the

Authors	Ag e	se x	PM F	e of symp .o	Type of Vaccin e	Begin of symptoms	Serology profile	treatment	outcom e
Zavala-Miran da et al.	23	F	N	wk after 1st dose	Viral vector	eyelid edema foamy urine hair loss	ANA;anti-dsDN A; low C3 and C4	mycophenolate mofetil; glucocorticoids; hydroxychloroquin e; diuretics	R
Kim et al.	60	F	N	after 2nd dose	Viral vector	asthenic;did not eat well	ANA; anti-dsDNA; anti-Sm;low C3 and C4	methylprednisolon e; cyclophosphamide ; Prednisolone; hydroxychloroquin	R
Nelson et al.	14	M	N	2 days afte 3rd dose	mRNA	non-photosensiti ve facial rash	ANA;anti-dsDN A; anti-Sm;anti-RN P low C3 and C4	e Prednisone; mycophenolate mofetil; Losartan; hydroxychloroquin e	R

viral vector vaccine. The majority of patients were women (3/5, 60%) and below 30 years of age (4/5,80%). Nephrotic syndromes characterized by edema and proteinuria developed in almost all

patients after vaccination, and renal biopsy confirmed FSGS. In addition to conservative treatment, all five patients received steroid therapy, and three also received immunosuppressive therapy. Most cases responded well to regular immunosuppression. However, Jha et al. reported a case of a 21-year-old male patient who developed de novo FSGS after ChAdOx1 nCoV-19 vaccination and did not respond to steroid + tacrolimus + rituximab therapy, unlike the other four patients [78]. It is difficult to establish a definite causal relationship between COVID-19 vaccination and FSGS, due to the small number of reported cases. Nevertheless, previous studies have suggested that mRNA vaccines may elicit T cell responses, and T-cell-mediated immune response could potentially trigger podocyte damage [82].

Overall, these findings suggest that COVID-19 vaccination may induce FSGS in some susceptible individuals. Further studies are needed to determine the underlying mechanisms and to identify risk factors associated with FSGS after COVID-19 vaccination.

Table 5. Reported cases of FSGS after COVID-19 vaccination

F, female; M, male; focal segmental glomeruloscler bs. F, GS; IHD, ischemic heart disease; TTP, thrombotic thrombocytopenic purpura; H, hyperhyroidism; HTP, hypertension; MH, Microscopic hematuria; NS, nephrotic syndrome; PLA2k, hyperhyroidism; HTP, hypertension; MH, Microscopic hematuria; NS, nephrotic syndrome; PLA2k, hyperhyroidism; HTP, hypertension; MH, Microscopic hematuria; NS, nephrotic syndrome; PLA2k, hyperhyroidism; HTP, hypertension; MH, Microscopic hematuria; NS, nephrotic syndrome; PLA2k, hyperhyroidism; HTP, hypertension; MH, Microscopic hematuria; NS, nephrotic syndrome; PLA2k, hyperhyroidism; HTP, hypertension; MH, Microscopic hematuria; NS, nephrotic syndrome; PLA2k, hyperhyroidism; HTP, hypertension; MH, Microscopic hematuria; NS, nephrotic syndrome; PLA2k, hyperhyroidism; HTP, hypertension; MH, Microscopic hematuria; NS, nephrotic syndrome; PLA2k, hyperhyroidism; HTP, hypertension; MH, Microscopic hematuria; NS, nephrotic syndrome; PLA2k, hyperhyroidism; HTP, hypertension; MH, Microscopic hematuria; NS, nephrotic syndrome; PLA2k, hyperhyroidism; HTP, hypertension; MH, Microscopic hematuria; NS, nephrotic syndrome; PLA2k, hyperhyroidism; HTP, hypertension; MH, Microscopic hematuria; NS, nephrotic syndrome; PLA2k, hyperhyroidism; HTP, hypertension; MH, Microscopic hematuria; NS, nephrotic syndrome; PLA2k, hyperhyroidism; HTP, hypertension; MH, Microscopic hematuria; NS, nephrotic syndrome; PLA2k, hyperhyroidism; HTP, hypertension; MH, hyperhyroidism; HTP, hy

3.1.5 Others

In addition to the aforementioned adverse events induced by COVID-19 vaccination, other

Authors	Ag e	se x	РМН	Timeline of sympto m	Type of accin	Begin of symptoms	Laboratory features	treatment	outcom e
Jha et al.	21	М	N	days aft :	Viral vector	facial puffiness; lower limb swelling	Scr:1.06mg/dl;protein : 4+; ALB:0.9 g/dl; Renal biospy: FSGS	steroid ; tacrolimus ; rituximab	NR
Dorman n et al.	20	F	Vegan diet	5 days after 1st dose	mRNA	generalize d edema	Scr:0.47 mg/dl;proteinuria; UPCR: 10.3 g/g;ALB: 120 mg/dl;	prednisolon;diuretic; ; lipid-lowering; vitamin D substitution	PR
Fenoglio et al.	24	F	N	after 2nd dose	mRNA	NS	Renal biospy: FSGS Renal biospy: FSGS	Glucocorticoids	NA
Lim et al.	29	М	N	7 days after 1st dose	mRNA	edema; decreased urine output	Scr:1.24mg/dL; protein:4+; ALB:2.5g/dL; UPCR: 6.12 g/g; C3:144mg/dL;C4:65 mg/dL	prednisolone; diuretics; angiotensin receptor blocker;statin	R
Mareg a et al.	80	F	TTP;HT; HTP;IH D	2 wk after 2nd dose	mRNA	weight increased; generalize d edema	Renal biospy: FSGS Scr :2 mg/dL;ALB: 2 g/dL proteinuria :300 mg/dL;MH; PLA2R Ab:Positive; kidney biopsy :FSGS superimposed on MN	Steroids; cyclophosphamide	R

autoimmune manifestations have also been reported in some cases, including ANCA-associated

nephritis, thrombotic microangiopathy (TMA), and others.

Kim et al. reported a case of a 72-year-old woman who presented with anorexia, abdominal pain, and fever after receiving the mRNA vaccine. Laboratory tests showed occult blood (2+), proteinuria (2+), microscopic hematuria, and elevated serum creatinine levels (1.25 mg/dL). Serological tests revealed positive ANCA titers and antibodies against MPO. Based on renal biopsy results, ANCA-associated pauci-immune crescentic glomerulonephritis was diagnosed. After high-dose steroid treatment and plasmapheresis, the patient's symptoms and renal function improved[83].

Fabritiis et al. reported a case of a 35-year-old previously bealthy man who developed moderate fatigue one day after receiving the first dose of mRN \ vaccine, coupled with dysgeusia, myalgia, pharyngodynia, and foamy urine. Laboratory tests showed nephrotic proteinuria, microhematuria. Kidney biopsy showed some ultrastructural alterations suggestive of an initial phase of renal TMA and complete remission of proteinuria and microhematuria was achieved in four weeks after high-dose steroid treatment[8.1. However, Bitzan et al. reported five cases of TMA after influenza vaccination before [8.7]. To date, there are few reports of thrombotic microangiopathy following COVID-1> vaccination, suggesting that the underlying pathogenic relationship remains to be explored.

3.2 Autoimmune rheurnatic diseases (ARDs)

3.2.1 Rheumatoid arthritis (RA)

Rheumatoid arthri is (i A) is an inflammatory autoimmune disease characterized by the presence of rheumatoid actor (RF) and anti-citrullinated protein antibodies (ACPAs) that cause inflammation[86]. Seven cases of de novo RA following COVID-19 vaccination have been reported, with a higher incidence in women (4/7, 57%)[14,87–91]. Four of these were reported after the mRNA vaccine and one after the Viral vector vaccine. Yonezawa et al. reported the first case of de novo seropositive RA after COVID-19 mRNA vaccination[87]. In most cases, patients presented with early symptoms of arthritis, such as morning stiffness, swelling, and pain. Serological tests showed positive RF and ACPA. Treatment included steroids, with four cases treated with methotrexate, two with hydroxychloroquine, and one with tocilizumab. Most patients responded well to the treatment and achieved varying degrees of clinical remission.

However, Nahra et al. reported that symptoms recurred in patients after the prednisone dosage was reduced to less than 10mg per day[88].

3.2.2 Antiphospholipid syndrome (APS)

Antiphospholipid syndrome (APS) is a unique form of autoantibody-induced thrombophilia characterized by recurrent thrombosis and pregnancy complications. Lupus anticoagulant is the most significant predictor of APS-related features[92]. Moreno-Torres et al. recently reported a case of APS following an mRNA COVID-19 vaccine. The patient, a 27-year-old woman with a previous history of selective immunoglobulin A deficiency and paucisymptomatic COVID-19, presented with fever, digital ischemia, and abdominal pain 36 hours after receiving the first dose of BNT162b2 mRNA vaccine. Laboratory tests showed the presence of lupus anticoagulant. The patient was treated with low-dose prednisone, hydroxychlorogum, adjusted low-molecular-weight-heparin (LMWH) and thrice-weekly hemodialys. 193.

In another case, Molina-Rios et al. reported a 47-year-old woman with a history of three pregnancies, two of which resulted in sportage is abortions. She presented with inflammatory polyarthralgia, bilateral synovitis, and bilateral Achilles tendon enthesopathy two weeks after receiving the first dose of the mRNA specine. Combined with laboratory data and imaging findings, SLE and secondary APS were considered [94].

3.2.3 Adult-onset Still's disease (AOSD)

Adult-onset Still's disease (AOSD) is a rare auto-inflammatory disorder of unknown etiology characterized by a high spiking fever, arthralgia, evanescent rash, and striking leucocytosis with neutrophilia[95]. A total of twenty-two cases of new-onset AOSD were reported in patients presenting with macroscopic hematuria following COVID-19 vaccination, with a male-to-female ratio of 4:7[96–110]. Ten cases were reported following the mRNA vaccine, with five after the second dose, and the remainder following the viral vector vaccination, with one case reported after the second dose. Fever was the first symptom in all patients after vaccination, which was sometimes accompanied by other symptoms, such as sore throat, arthritis, headache, and others. As the disease progressed, most patients developed skin rashes. Laboratory tests showed elevated leukocytosis and CRP in most patients, while some patients showed an increase in liver enzymes. The vast majority of patients respond to steroid therapy, with a few requiring tocilizumab therapy.

However, Gasparotto et al. reported a case of a 50-year-old female who did not go into remission after steroid and anti-IL1 treatment[101].

The exact pathogenesis of AOSD is not fully understood, but previous studies have shown that innate immune system activation is involved, with Toll-like receptors (TLRs) possibly activating the innate immune system with subsequent cytokine overproduction, especially ongoing aberrant IL-1, IL-18, IL-6, and TNF- α [95].

3.2.4 ANCA-associated vasculitis (AAV) and Giant cellarteritis(GCA)

Antineutrophil cytoplasmic autoantibodies (ANCA) associated vasculitis (AAV) is a rare autoimmune disorder that involves severe small-vessel vasculitis and is characterized by a loss of tolerance to neutrophil primary granule proteins such as leuk proteinase 3 (PR3-ANCA) or myeloperoxidase (MPO-ANCA). AAV is classified into it ree types based on clinical features, namely granulomatosis with polyangiitis (GPA), nicroscopic polyangiitis (MPA), and eosinophilic GPA (EGPA)[111]. A total of 17 new on et AAV cases have been reported, including 5 cases of PR3-ANCA vasculitis, 9 cases of M. O-ANCA vasculitis, and 3 cases of dual-positive MPO- and PR3-ANCA vasculitis[112–12c] The majority of cases were women (11/17, 64.7%). Of these 17 cases, 13 cases were reported following the mRNA vaccines, 3 were reported following viral vector vaccines, and 1 was reported following inactivated vaccines. All patients received steroid therapy, while some also received hemodialysis (2/17,11.8%), plasmapheresis (7/17,41.2%), cyclophosphamic (11/17,64.7%), and rituximab(6/17,35.3%). Christodoulou et al. reported the first case c. a h althy patient who developed de novo MPO-ANCA vasculitis shortly after COVID-19 vaccu, tion and responded to steroids and cyclophosphamide but relapsed immediately after COVID-19 infection[121]. This finding suggests that both SARS-CoV-2 infection and vaccination may induce vasculitis and involve similar immune mechanisms.

Furthermore, So et al. have reported a new case of new-onset MPA following COVID-19 vaccination. A 42-year-old healthy male presented with general weakness, shortness of breath, edema, gross hematuria, and significant weight loss after receiving a second dose of mRNA vaccine. Elevated MPO antibodies and histological findings lead to the diagnosis of MPA. After receiving glucocorticoid therapy, rituximab, and plasma exchange, the patient's symptoms

improved[129]. However, the exact mechanism by which COVID-19 vaccines induce AAV is not yet well understood.

Giant cell arteritis (GCA) is a rare inflammatory disease affecting medium and large blood vessels, with clinical manifestations including headache, scalp tenderness, jaw and tongue pain, and visual disturbances[130]. There were five new-onset cases of GCA reported, with three patients developing symptoms after the mRNA vaccine and one patient after the first dose of the viral vector vaccine[131–135]. Four (80%) patients presented with headaches, while two (40 %) patients presented with jaw claudication. Scalp tenderness was observed in two (40%) cases. Most patients responded to steroid therapy. Mungmungpuntipantip a .1. suggest that COVID-19 vaccination may increase blood viscosity, which may 1 and to inflammation resulting in arteritis[136]. However, the underlying pathogenesis of CA remains unclear and may be associated with COVID-19 vaccines.

3.2.5 Sjogren's syndrome (SS) and Behçet's visease (BD)

Ramos-Casals et al. documented the fine case of subclinical Sjogren's syndrome (SS) occurring 10 days after the first dose of the CnAdOx1 nCoV-19 vaccine (Oxford/AstraZeneca). A 55-year-old male with a history of colon parcinoma presented with widespread petechiae, bleeding gums, and hematuria following vaccine ticn. Laboratory tests revealed a platelet count of 3 x 10⁹/L, positive IgG antibodies, ANA, and parti-Ro52 antibodies[137].

Tagini et al. described the 1 st case of a new-onset Behçet's disease (BD) developing 15 days after the second dose of the SARS-CoV-2 mRNA-1273 vaccine. A woman in her late 20s with a medical history of polycostic ovary syndrome presented with a 1-week history of general malaise and her first episode of painful oral and genital ulcers after vaccination. BD was suspected based on clinical presentation, and the patient rapidly recovered after receiving prednisone 1 mg/kg/day[138].

3.3 Autoimmune hepatitis (AIH)

Autoimmune hepatitis (AIH) is a chronic liver disease characterized by elevated serum transaminase levels, elevated immunoglobulin G levels, the presence of autoantibodies, and interface hepatitis on liver histology[139]. The first case of AIH following COVID-19 vaccination was reported by Bril et al. in a 35-year-old female who developed AIH one week after receiving

the first dose of COVID-19 vaccine (Pfizer-BioNTech) in her third month postpartum[140]. Although immunoglobulin G levels were not elevated as typically seen in AIH, histology showed the presence of eosinophils, which are also observed in liver damage caused by drugs or toxins. However, both conditions have also been reported in AIH[141,142]. To date, COVID-19 vaccines that induce AIH include mRNA vaccines, viral vector vaccines, and inactivated vaccines, with mRNA vaccines accounting for the majority and inactivated vaccines accounting for the least[15,140,143–168]. Clayton-Chubb et al. reported for the first time a case of adenovirus-based vaccine eliciting AIH. A 36-year-old male physician with a history of hypertension but no history of liver disease developed AIH following the first dose of the ChAdOx1 nCoV-19 vaccine (Oxford-AstraZeneca)[152]. Mekritthikrai et al. reported the Grs. case of AIH flare-up after receiving an inactivated COVID-19 vaccine. A 52-year-old woman without previous liver disease was diagnosed with AIH after receiving 2 do. s of inactivated COVID-19 vaccine (CoronaVac)[157].

Although an increasing number of process have linked COVID-19 vaccination to the development of AIH, the mechanisms remain unclear. Vojdani et al. found that antibodies to the SARS-CoV-2 spike protein cross-reacted with transglutaminase 3 (TTG3), transglutaminase 2(TTG2), and other proteins, suggeting that SARS-CoV-2 may trigger autoimmunity[169]. Furthermore, previous reports less bed a relationship between vaccination and the development of AIH, including influence v. cines[170], which suggest that COVID-19 vaccines may also induce AIH. The cases presented above indicate that different types of vaccines have different potentials for inducing a toimmunity, and the mechanisms by which they promote autoimmunity may also differ slightly. For mRNA vaccines, adjuvant activity and binding to pattern recognition receptors (PRRs), such as Toll-like receptors, may trigger T and B cell immune responses[171,172]. For viral vector vaccines, adjuvants or binding to model receptors, particularly TLR9, may be involved[173]. Inactivated vaccines may exert immune effects through adjuvants and molecular mimicry[157].

3.4 Type 1 diabetes mellitus (T1DM)

Type 1 diabetes mellitus (T1DM) is an autoimmune endocrine disorder characterized by symptoms such as polyuria, nocturia, enuresis, lethargy, polydipsia, weight loss, and abdominal

pain[174]. Out of the 13 cases analyzed (6 men and 7 women), approximately 54% did not have any medical history of autoimmune diseases, while 15% of patients had a history of vitiligo, type 2 diabetes mellitus, and Hashimoto's thyroiditis[175–183]. While 10 patients received the mRNA vaccine, 2 received the inactivated vaccine. Almost all of the patients exhibited classic symptoms of diabetes, such as thirst, polyuria, polydipsia, and fatigue, and showed remission after insulin treatment, with one patient getting worse after medical nutrition therapy.

Tang et al. reported the first case of a 50-year-old healthy male who developed fulminant type 1 diabetes mellitus (FT1DM) after receiving an inactivated COVID-19 vaccine. The patient experienced fever and an abrupt onset of polydipsia and polydipsis and polydipsis after vaccination. Laboratory tests at presentation revealed hyperglycemia, '.eto.'is, metabolic acidosis, and a positive result for susceptibility human leukocyte and gen (HLA) alleles for FT1DM (DQB1*02:03/03:03 and DRB1*09:01/09:01). However, the patient's islet function was almost completely lost 4 weeks after initial presentation. Tat. genesis of FT1DM, indicating that vaccination might trigger autoimmunity in individual with susceptible genetic backgrounds and cause FT1DM[176]. Additionally, Sasaki et al. proposed that there might not be a single mechanism responsible for the loss of islet function and the development of hyperglycemia associated with Covid-19 vaccination, as nev-one of T1DM patients with positive autoantibodies developed symptoms 4-7 weeks after vaccination, while patients with negative autoantibodies showed symptoms within a week after vaccination. The type of vaccine may also be a contributing factor to the difference in onset imes[181].

MDA5 is a crucial innate pathogen recognition protein that has been shown to play a role in the immune response to COVID-19 mRNA vaccines. According to Sakurai et al., MDA5 recognizes RNA from these vaccines and triggers the synthesis of type I interferons. This immune response may interfere with insulin production, proinsulin conversion, and mitochondrial function in pancreatic β-cells, leading to the development of diabetes[180].

3.5 Autoimmune hemolytic anemia(AIHA)

To date, studies on vaccine-induced autoimmune hematologic disorders have been focused on cases of vaccine-associated thrombosis with thrombocytopenia (VITT), while reports of other vaccine-related hematologic diseases are uncommon. Autoimmune hemolytic anemia (AIHA) is one such rare disorder characterized by the accelerated destruction of autologous red blood cells (RBCs) due to autoantibodies[184].

Of the 9 new-onset cases of AIHA reported, of which 6 patients developed symptoms following the mRNA vaccine, and 3 patients developed symptoms after the viral vector vaccine[185–190]. In laboratory tests, all the patients showed decreased levels of Hb and haptoglobin, increased levels of LDH and bilirubin, and a positive of antiglobulin test (DAT). Treatment involved steroid therapy for all patients, while 4 (4'%) patients were treated with rituximab or immune globulin, and 2 (22%) patients received supportive RBC transfusions. One patient received plasmapheresis or mycophenolate mofeu.

The mechanism by which COVID-19 vaccin's and uce AIHA remains unclear. Angileri et al. proposed that molecular mimicry may 'e 'nvo'ved. Ankyrin-1 (ANK-1) is an erythrocyte membrane protein that is essential for eryth, cyte differentiation and function. They found that ANK-1 shares a putative immunogonic entigenic epitope (amino acids LLLQY) with 100% identity with Spike's predicted immunogenic epitope 750-SNLLLQYGSFCTQL-763 for B cells. Thus, the viral spike glycopropin encoded by mRNA vaccines could induce the production of antibodies against spike protein, which may cross-react with ANK-1 RBC protein through molecular mimicry, 'eacing to AIHA[191].

3.6 Others

In addition to the adverse events previously described, COVID-19 vaccination has also been associated with various autoimmune manifestations. These include vaccine-induced immune thrombocytopenia and thrombosis (VITT), myocarditis, alopecia areata(AA), autoimmune thyroid diseases, and Guillain-barre syndrome (GBS). Pavord et al. conducted a prospective cohort study involving 294 patients with suspected VITT. The syndrome is characterized by thrombosis, thrombocytopenia, elevated D-dimer, and positive platelet factor 4 (PF4) antibodies, which were observed 5 to 30 days after SARS-CoV-2 vaccination [192]. Myocarditis is another rare

complication reported after COVID-19 vaccination. Fichadiya et al. reported a case of a 60-year-old healthy male with no past medical history who developed heart failure (NHYA class 4) symptoms and suspected myocarditis four weeks after receiving the first dose of COVID-19 vaccine (mRNA1273, Moderna)[193]. Alopecia Areata(AA), classified as an autoimmune disease with an unknown cause, has also been linked to COVID-19 vaccination. Lee et al. reported a case of an 80-year-old man who developed AA after the first dose of the COVID-19 vaccine(BNT162b2)[194]. Additionally, several thyroid disorders such as Graves' disease, subacute thyroiditis, and others, have been reported following COVID-19 vaccination[195]. Guillain-Barré syndrome (GBS) is an acute disorder of the nervous system and is one of the autoimmune neurological diseases. McKean and Chircop reported a case of a 48- year-old man with dyslipidemia who developed GBS following the first dose of the COVID-19 vaccine (Vaxzevria)[196].

Recent findings suggest that the incidence of attrimmune diseases triggered by COVID-19 vaccines is on the rise, highlighting the pressurg need to identify high-risk and vulnerable populations. Furthermore, it is essential to gether more evidence to confirm the link between COVID-19 vaccines and autoimmunity. To this end, several mechanisms have been proposed to elucidate the causal relationship, which will be detailed in the subsequent section.

4 Mechanisms of CCV1D-19 Vaccine-induced Autoimmune Diseases

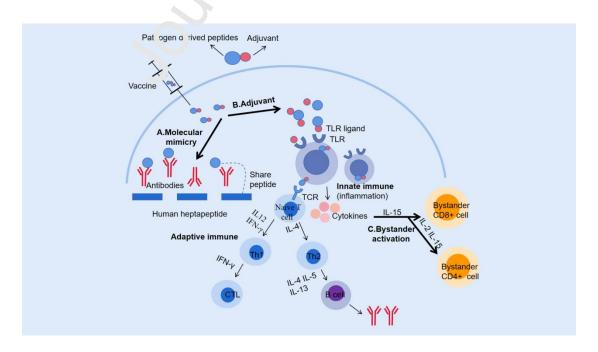

Fig.1. Schematic illustration of mechanisms inducing autoimmune diseases following COVID-19 vaccination. A. Following vaccination, vaccine antigens can trigger an immune response in the body. However, due to the presence of a heptapeptide that is shared between the SARS-CoV-2 spike glycoprotein and human proteins, vaccine antigens may also attack human proteins with similar structures via the molecular mimicry pathway. B. Adjuvants in vaccines can act as ligands for pattern recognition receptors (PRRs), such as toll-like receptors (TLR), bind to them to mobilize innate immune cells and secrete massive cytokines, and induce an innate immune response. Additionally, adjuvants also enhance the induction of adaptive immune responses to vaccine antigens. Upon binding to T-cell receptors (TCRs), antigens activate naive T-cells, which differentiate into Th1 or Th2 cells under the influence of different cytokines. Th1 cells primarily stimulate cellular responses, including the production of cytotoxic T lymphocytes (CTLs) that can eliminate infected cells, while Th2 cells promote humoral responses, such as B-cell proliferation, differentiation, and secretion of neutralizing antibodies. C. During the innate immune response following vaccination, the immune system produces a large number of cytokines, which may induce au oimi unity through the bystander activation pathway. This includes the activation of bystander CD? 1 ells primarily under the action of IL-15 and the activation of CD4⁺T cells primarily under the incluence of IL-2. PRRs, pattern recognition receptors; TLR, Toll-like receptor; TCR, T cell magnet; CTL, Cytotoxic T lymphocyte.

4.1 Molecular Mimicry and Immune Cross-reaction

The term molecular mimicry refers to the soluctural similarity between specific human proteins and certain disease-causing elements contained in vaccines. This similarity may result in immune cross-reaction, where the immune system mistakes human proteins for pathogens and attacks them, leading to autoimmune diseases [69]. Segal et al. have suggested several examples of vaccine-induced autoimmune diseases associated with molecular mimicry and immunological cross-reaction. These include inducing (H1N1) vaccines and Guillain-Barre syndrome(GBS), hepatitis B virus vaccines and multiple sclerosis (MS), and human papillomaviruses (HPV) and systemic lupus erythematosus (SLE) [69]. The mechanisms of molecular mimicry and immune cross-reaction may also play an important role in inducing autoimmune diseases following post-SARS-CoV-2 vaccination. Kanduc et al. have analyzed abundant heptapeptide sharing between SARS-CoV-2 spike glycoprotein and human proteins[197]. Therefore, antibodies produced by the body against the SARS-CoV-2 spike protein after vaccination may cross-react with the host and cause autoimmune diseases.

4.2 Adjuvants

Adjuvants are substances that accelerate, prolong, or enhance antigen-specific immune responses without having any specific antigenicity. They stimulate the immune system and

increase the response to vaccines [198]. Toll-like receptors (TLRs) are a group of PRRs present on the innate immune system cells that recognize pathogens and initiate a response to infection. Adjuvants act as TLR ligands, binding to TLRs and leading to the initiation of innate immune responses, followed by adaptive immune responses [199]. However, adaptive antibody responses can also occur even in the absence of TLR ligands, as noted by Gavin et al.[200]. The concept of "ASIA-Autoimmune/inflammatory Syndrome Induced by Adjuvants" has been proposed by Shoenfeld and Agmon-Levin, suggesting that adjuvants can trigger immune-mediated diseases [201]. Nevertheless, more studies are needed to confirm the role of adjuvants in the development of COVID-19 vaccine-mediated autoimmune disease.

4.3 Bystander Activation

Bystander activation refers to the cytokine-dependent. T and B cell receptor-independent activation of T and B cells [202,203]. In viral infections, Tough et al. reported for the first time that T-cell proliferation is driven by cytokines in the drift TCRs and that memory cells may require minimal TCR ligation or be completely and pendent of TCRs. They require only intermittent exposure to IFN I released during viral infection to promote the long-term memory carried by CD8+ cells [204]. Additionally, Boy na raggested that bystander activation of CD4+ T cells may involve IL-2 and other cytokines 205, In adjuvant-containing vaccines or adjuvants alone, T cells can be activated via bystander pathonal and the mass secretion of cytokines may be sufficient to induce autoimmune pathologals, such as rheumatoid arthritis (RA), systemic lupus erythematosus (SLE), and type 1 diabetes [202]. Therefore, it is highly probable that bystander activation is involved in the autoimmunity phenomena that occur following COVID-19 vaccination.

4.4 Others

In addition to the mechanisms discussed above, two other mechanisms involved in the development of vaccine-induced autoimmune diseases are epitope diffusion and polyclonal activation of B cells. Epitope spreading(ES) refers to an immune response to an epitope that is different from the dominant epitope and has no cross-reaction. This immune response can spread to different epitopes on the same protein (intramolecular ES) or to epitopes on other proteins

(intermolecular ES) [206]. Studies by Cornaby et al. have shown that intermolecular and intramolecular B cell ES contribute to the development of numerous autoimmune diseases, including rheumatoid arthritis, systemic lupus erythematosus, Graves' disease, and Multiple sclerosis [207].

Polyclonal activation and proliferation of B cells are induced by long-lasting or constant immune system activation[208]. In some cases, this activation leads to the formation of circulating immune complexes, which can eventually cause damage to self-tissues.

5 conclusion

Since the outbreak of COVID-19, its impact on the glob. I economy, politics, and other aspects has been significant. In December 2021, the SAR: CoV-2 Omicron variant quickly became the dominant strain in the COVID-19 panden ic. Potably, Omicron contains numerous mutations in the spike protein that confer high immune evasion, and Shen's research suggests that a booster dose of the COVID-19 vaccine is critical or generating neutralizing antibody responses against Omicron [209]. Given Omicron's high infectivity, although it is less pathogenic than previous strains, a large number of cases would still overwhelm healthcare systems[210]. In this case, further optimization of the COVID-19 vaccine, such as changing the route of administration or adjusting vaccination strategies (e.g., adopting sequential immunization), is of great significance for controlling infections and alleviating public health pressure[211]. However, it is important not to ignore the potatial side effects of vaccination.

In this comprehencive review, we have discussed rare autoimmune diseases that may potentially arise following COVID-19 vaccination, such as autoimmune glomerulonephritis, autoimmune rheumatic diseases, and autoimmune hepatitis, among others. However, the true incidence of these diseases after vaccination remains difficult to determine, as not all cases are or will be reported. Further exploration is necessary to establish a causal relationship between COVID-19 vaccines and the aforementioned autoimmune diseases.

It is important to emphasize that vaccines are generally safe and necessary for disease prevention. The benefits of COVID-19 vaccination significantly outweigh the theoretical risks, and we strongly encourage worldwide vaccination to build immune protection in the population.

Nevertheless, it is our responsibility to remain vigilant and actively understand the serious adverse events associated with COVID-19 vaccines, critically evaluate vaccine safety, and increase public and healthcare worker awareness regarding vaccination. This will enable prompt identification, diagnosis, and treatment of these autoimmune diseases following vaccination through the recognition of their clinical and laboratory features.

Declarations

Competing interests

The authors declare that they have no known competing final interests or personal relationships that could have appeared to influence the work reported in this paper.

Authors' contributions

Study concept and design: Q.G.L. and X.X.L. Perature search and data collection: M.G., Drafting of the manuscript: M.G., X.X.L. unit Q.G.L. X.M.C. and Q.G.L. made critical revisions of the review. All authors real and approved the final manuscript. Q.G.L. takes responsibility for the integrity of the content and and the accuracy of analysis.

Funding

This study was supported by Beijing Natural Science Foundation 7202188

Availability of data and macrials

Data will be made wail ble on request.

References

- [1] https://www.who.int/director-general/speeches/detail/who-director-general-s-opening remarks-at-the-media-briefing-on-covid-19---11-march-2020(accessed 1 January 2023)
- [2] https://coronavirus.jhu.edu (accessed 31 January 2023)
- [3] Coping with COVID. Nat Immunol 2021;22:255–255. https://doi.org/10.1038/s41590-021-00900-w.
- [4] https://www.who.int/health-topics/vaccines-and-immunization#tab=tab_1(accessed 1

- January 2023)
- [5] https://www.who.int/teams/blueprint/covid-19/covid-19-vaccine-tracker-and-landscape (accessed 31 January 2023)
- [6] Dhama K, Dhawan M, Tiwari R, Emran TB, Mitra S, Rabaan AA, et al. COVID-19 intranasal vaccines: current progress, advantages, prospects, and challenges. Hum Vaccines Immunother 2022;18:2045853. https://doi.org/10.1080/21645515.2022.2045853.
- [7] The COVID-19 Genomics UK (COG-UK) consortium, Volz E, Mishra S, Chand M, Barrett JC, Johnson R, et al. Assessing transmissibility of SARS-CoV-2 lineage B.1.1.7 in England. Nature 2021;593:266–9. https://doi.org/10.1038/s41586-021-c²⁴⁻0-x.
- [8] Tegally H, Wilkinson E, Giovanetti M, Iranzadeh A, Γ nseca V, Giandhari J, et al. Detection of a SARS-CoV-2 variant of concern in S uth Africa. Nature 2021;592:438–43. https://doi.org/10.1038/s41586-021-03402-9.
- [9] Faria NR, Mellan TA, Whittaker C, Clandi LM, Candido D da S, Mishra S, et al. Genomics and epidemiology of the P.1 SARS-CoV-2 I neage in Manaus, Brazil. Science 2021;372:815–21. https://doi.org/10.1126/science.abh2c.14.
- [10] Novelli G, Colona V, Pandol' A rocus on the spread of the delta variant of SARS-CoV-2 in India. Indian J Med Res 2021;153:537. https://doi.org/10.4103/ijmr.ijmr_1353_21.
- [11] Gao S, Guo H, Luo G Calicron variant (B.1.1.529) of SARS-CoV-2, a global urgent public health alert! J Mc 1 Vi. of 2022;94:1255–6. https://doi.org/10.1002/jmv.27491.
- [12] Tibbetts JH. Will a COVID Vaccine Be Accepted? BioScience 2020:biaa133. https://doi.org/10.1093/biosci/biaa133.
- [13] Fenoglio R, Lalloni S, Marchisio M, Oddone V, De Simone E, Del Vecchio G, et al. New Onset Biopsy-Proven Nephropathies after COVID Vaccination. Am J Nephrol 2022;53:325– 30. https://doi.org/10.1159/000523962.
- [14] Safary A, Esalatmanesh K, Eftekharsadat AT, Jafari Nakjavani M-R, Khabbazi A. Autoimmune inflammatory rheumatic diseases post-COVID-19 vaccination. Int Immunopharmacol 2022;110:109061. https://doi.org/10.1016/j.intimp.2022.109061.

- [15] Londoño M-C, Gratacós-Ginès J, Sáez-Peñataro J. Another case of autoimmune hepatitis after SARS-CoV-2 vaccination still casualty? J Hepatol 2021;75:1248–9. https://doi.org/10.1016/j.jhep.2021.06.004.
- [16] Martino MD, Chiappini E, Galli L. Vaccines and Autoimmunity n.d. https://doi.org/10.1177/039463201302600201.
- [17] Lai KN, Tang SCW, Schena FP, Novak J, Tomino Y, Fogo AB, et al. IgA nephropathy. Nat Rev Dis Primer 2016;2:16001. https://doi.org/10.1038/nrdp.2016.1.
- [18] Abdel-Qader DH, Hazza Alkhatatbeh I, Hayajneh W, Annab E. Al Meslamani AZ, Elmusa RA. IgA nephropathy in a pediatric patient after receiving the first dose of Pfizer-BioNTech COVID-19 vaccine. Vaccine 2022;40:2528–30.https://doi.org/.0.1016/j.vaccine.2022.03.003.
- [19] Mohamed MMB, Wickman TJ, Fogo AB, Vel CQ. De Novo Immunoglobulin A Vasculitis

 Following Exposure to SARS-CoV-2 Immunization. Ochsner J 2021;21:395–401.

 https://doi.org/10.31486/toj.21.0083.
- [20] Niel O, Florescu C. IgA nephropatily presenting as rapidly progressive glomerulonephritis following first dose of CWID-19 vaccine. Pediatr Nephrol 2022;37:461–2. https://doi.org/10.1007/s0/467/21-05351-x.
- [21] Okada M, Kikuchi E, Nagasawa M, Oshiba A, Shimoda M. An adolescent girl diagnosed with IgA neph. no hv .ollowing the first dose of the COVID-19 vaccine. CEN Case Rep 2022;11:376–9. https://doi.org/10.1007/s13730-021-00679-7.
- [22] Fujita Y, Yoshida K, Ichikawa D, Shibagaki Y, Yazawa M. Abrupt worsening of occult IgA nephropathy after the first dose of SARS-CoV-2 vaccination. CEN Case Rep 2022;11:302–8. https://doi.org/10.1007/s13730-021-00670-2.
- [23] Yokote S, Ueda H, Shimizu A, Okabe M, Yamamoto K, Tsuboi N, et al. IgA nephropathy with glomerular capillary IgA deposition following SARS-CoV-2 mRNA vaccination: a report of three cases. CEN Case Rep 2022;11:499–505. https://doi.org/10.1007/s13730 -022-00707-0.

- [24] Anderegg MA, Liu M, Saganas C, Montani M, Vogt B, Huynh-Do U, et al. De novo vasculitis after mRNA-1273 (Moderna) vaccination. Kidney Int 2021;100:474–6. https://doi.org/10.1016/j.kint.2021.05.016.
- [25] Klomjit N, Alexander MP, Fervenza FC, Zoghby Z, Garg A, Hogan MC, et al. COVID-19 Vaccination and Glomerulonephritis. Kidney Int Rep 2021;6:2969–78. https://doi.org/10.1016/j.ekir.2021.09.008.
- [26] Lo WK, Chan KW. Gross haematuria after mRNA COVID -19 vaccination in two patients with histological and clinical diagnosis of IgA nephropathy Nephrology 2022;27:110–1. https://doi.org/10.1111/nep.13992.
- [27] Hanna C, Herrera Hernandez LP, Bu L, Kizilbash S, Naje a L, Rheault MN, et al. IgA nephropathy presenting as macroscopic hematuria in 2 pediatric patients after receiving the Pfizer COVID-19 vaccine. Kidney Int 2021;100:763–6. https://doi.org/10.1016/j.kint.2021.06.032.
- [28] Nihei Y, Kishi M, Suzuki H, Koizun. A, Yoshida M, Hamaguchi S, et al. IgA Nephropathy with Gross Hematuria Following COVID-19 mRNA Vaccination. Intern Med 2022;61:1033–7. https://doi.org/10.2169/internal/ne licine.8787-21.
- [29] Abramson M, Mon-Wei `u S, Campbell KN, Chung M, Salem F. IgA Nephropathy After SARS-CoV-2 Vaccine ion. Zidney Med 2021;3:860–3. https://doi.org/10.1016/j.xkme.2021 .05.002.
- [30] Park K, Miyake S, Tai C, Tseng M, Andeen NK, Kung VL. Letter regarding: "A Case of Gross Hematuria and IgA Nephropathy Flare-Up Following SARS-CoV-2 Vaccination." Kidney Int Rep 2021;6:2246–7. https://doi.org/10.1016/j.ekir.2021.06.007.
- [31] Lim J-H, Kim M-S, Kim Y-J, Han M-H, Jung H-Y, Choi J-Y, et al. New-Onset Kidney Diseases after COVID-19 Vaccination: A Case Series. Vaccines 2022;10:302. https://doi.org/10.3390/vaccines10020302.

- [32] Kudose S, Friedmann P, Albajrami O, D'Agati VD. Histologic correlates of gross hematuria following Moderna COVID-19 vaccine in patients with IgA nephropathy. Kidney Int 2021;100:468–9. https://doi.org/10.1016/j.kint.2021.06.011.
- [33] Horino T, Sawamura D, Inotani S, Ishihara M, Komori M, Ichii O. Newly diagnosed IgA nephropathy with gross haematuria following COVID-19 vaccination. QJM Int J Med 2022;115:28–9. https://doi.org/10.1093/qjmed/hcab305.
- [34] Srinivasan V, Geara AS, Han S, Hogan JJ, Coppock G. Need for symptom monitoring in IgA nephropathy patients post COVID-19 vaccination. C. Nephrol 2022;97:193–4. https://doi.org/10.5414/CN110689.
- [35] Morisawa K, Honda M. Two patients presenting 1, A hephropathy after COVID-19 vaccination during a follow-up for asymptomatic hearth and Pediatr Nephrol 2022;37:1695–6. https://doi.org/10.1007/s00467-022-05518-0.
- [36] Alonso M, Villanego F, Segurado Ó, Vigar (L.), Orellana C, Quiros P, et al. IgA de novo en trasplante renal tras vacunación frent (a SARS-CoV-2. Nefrología 2021:S0211699521002587. https://doi.org/10.1016/j.nefro.2021.11.002.
- [37] Mokos M, Bašić-Jukić N. IgA ne ob opathy following SARS-CoV -2 vaccination in a renal transplant recipient with a history of aristolochic acid nephropathy. Ther Apher Dial 2022;26:667–8. https://doi.org/10.1111/1744-9987.13765.
- [38] Fenoglio R, Lalloi i S, Marchisio M, Oddone V, De Simone E, Del Vecchio G, et al. New Onset Biopsy-Prove i Nephropathies after COVID Vaccination. Am J Nephrol 2022;53:325–30. https://doi.org/10.1159/000523962.
- [39] Chen Y-S, Yang C-W, Tsai C-C, Ang M-D, Chou S-F, Chiang W-C, et al. Newly-diagnosed immunoglobulin A nephropathy with increased plasma galactose-deficient-IgA 1 antibody associated with mRNA COVID-19 vaccination: a case report. J Int Med Res 2022;50:030006052211296. https://doi.org/10.1177/03000605221129674.
- [40] Ran E, Wang M, Wang Y, Liu R, Yi Y, Liu Y. New-onset crescent IgA nephropathy following the CoronaVac vaccine: A case report. Medicine (Baltimore) 2022;101:e30066. https://doi.org/10.1097/MD.000000000000000000066.

- [41] Nakatani S, Mori K, Morioka F, Hirata C, Tsuda A, Uedono H, et al. New-onset kidney biopsy-proven IgA vasculitis after receiving mRNA-1273 COVID-19 vaccine: case report. CEN Case Rep 2022;11:358–62. https://doi.org/10.1007/s13730-021-00677-9.
- [42] Ronco P, Beck L, Debiec H, Fervenza FC, Hou FF, Jha V, et al. Membranous nephropathy. Nat Rev Dis Primer 2021;7:69. https://doi.org/10.1038/s41572-021-00303-z.
- [43] Caza TN, Cassol CA, Messias N, Hannoudi A, Haun RS, Walker PD, et al. Glomerular Disease in Temporal Association with SARS-CoV-2 Vaccination: A Series of 29 Cases. Kidney360 2021;2:1770–80. https://doi.org/10.34067/KID.0005372021.
- [44] Thammathiwat T, Chompuk L, Worawichawong S, Boonpuc, navig V, Sirilak S, Pongcharoen S, et al. Membranous Nephropathy following Full-Dose of hactivated SARS-CoV-2 Virus Vaccination: A Case Report and Literature Review. Vaccines 2022;11:80. https://doi.org/10.3390/vaccines11010080.
- [45] Da Y, Goh GH, Khatri P. A case of memorances nephropathy following Pfizer–BioNTech mRNA vaccination against COVID-19. Kidney Int 2021;100:938–9. https://doi.org/10.1016/j.kint.2021.07.016.
- [46] Gueguen L, Loheac C, Saidan N, Khatchatourian L. Membranous nephropathy following anti-COVID-19 mRMA vaccination. Kidney Int 2021;100:1140–1. https://doi.org/10.1016/j.kipt.2021.08.006.
- [47] Rashid W, Mouse H, Khan J, Ijaz F, Ezell GD. A Case of Membranous Nephropathy Hypothesized to be Associated With COVID-19 Vaccine. Cureus 2022. https://doi.org/10.7759/cureus.24245.
- [48] Psyllaki A, Stavrakaki I, Androvitsanea A, Gakiopoulou H, Petrakis I, Stylianou K. Two cases of glomerular involvement after vaccination against COVID-19: epiphenomenon or causality? Clin Kidney J 2022;15:574–5. https://doi.org/10.1093/ckj/sfab252.
- [49] Chavarot N, Padden M, Amrouche L, Malard S, Scemla A, Sberro-Soussan R, et al. De novo posttransplant membranous nephropathy following BNT162b2 mRNA COVID-19 vaccine in a kidney transplant recipient. Am J Transplant 2022;22:3188–9. https://doi.org/10.1111/ajt.17166.

- [50] Paxton L, McMahon L, Wong L. De novo PLA2R positive membranous nephropathy following BNT162b2 mRNA COVID-19 vaccine. Intern Med J 2022;52:2191–2. https://doi.org/10.1111/imj.15915.
- [51] Saigal M, Taduri G, Gudditi S, Herur S, Alaparthi P, Kinjarapu S. POS-872 Post covid vaccination- new onset glomerulonephritis- a mere co incidence or a impending reality?? Kidney Int Rep 2022;7:S377. https://doi.org/10.1016/j.ekir.2022.01.910.
- [52] Fornara L, Musetti G, Guglielmetti G. E NOVO GLOMERULONEPHRITIDES FOLLOWING BNT162B2 COVID-19 VACCINE: A CASE S. P.IES n.d.
- [53] Garg A, Androga A L, Grande P J. POS-897 A CASE OF DE NOVO NELL-1 MEMBRANOUS NEPHROPATHY POST COVID-19 VACCINATION. Kidney Int Rep 2022;7:S389. https://doi.org/10.1016/j.ekir.2022.01 750
- [54] McDonald I, Murray SM, Reynolds CJ, Altmann DM, Boyton RJ. Comparative systematic review and meta-analysis of reactogenicity imagenicity and efficacy of vaccines against SARS-CoV-2. Npj Vaccines 2021;6: 4. h ps://doi.org/10.1038/s41541-021-00336-1.
- [55] Debiec H, Ronco P. PLA 2 R Autoantibodies and PLA 2 R Glomerular Deposits in Membranous Nephropathy. N Engl J Med 2011;364:689–90. https://doi.org/10.1056/NFJNA-1011678.
- [56] Anders H-J, Saxena P Zh o M, Parodis I, Salmon JE, Mohan C. Lupus nephritis. Nat Rev Dis Primer 2020;6.7. ht ps://doi.org/10.1038/s41572-019-0141-9.
- [57] Patil S, Patil A. Syr temic lupus erythematosus after COVID-19 vaccination: A case report. J Cosmet Dermatol 2021;20:3103–4. https://doi.org/10.1111/jocd.14386.
- [58] Nune A, Iyengar KP, Ish P, Varupula B, Musat CA, Sapkota HR. The Emergence of new-onset SLE following SARS-CoV-2 vaccination. QJM Int J Med 2021;114:739–40. https://doi.org/10.1093/qjmed/hcab229.
- [59] Hidaka D, Ogasawara R, Sugimura S, Fujii F, Kojima K, Nagai J, et al. New-onset Evans syndrome associated with systemic lupus erythematosus after BNT162b2 mRNA COVID-19 vaccination. Int J Hematol 2022;115:424–7. https://doi.org/10.1007/s12185-021-03243-2.

- [60] Gamonal SBL, Marques NCV, Pereira HMB, Gamonal ACC. New-onset systemic lupus erythematosus after ChAdOX1 nCoV-19 and alopecia areata after BNT162b2 vaccination against SARS-CoV-2. Dermatol Ther 2022;35. https://doi.org/10.1111/dth.15677.
- [61] Molina-Rios S, Rojas-Martinez R, Estévez-Ramirez GM, Medina YF. Systemic lupus erythematosus and antiphospholipid syndrome after COVID-19 vaccination. A case report. Mod Rheumatol Case Rep 2023;7:43–6. https://doi.org/10.1093/mrcr/rxac018.
- [62] Wang H, Sun Y, Lan CE. Systemic lupus erythematosus with acrocyanosis after AstraZeneca COVID -19 vaccination. Kaohsiung J Med Sci 2022;38:1230—. https://doi.org/10.1002/ kjm2.12630.
- [63] N AM, Saleh AM, Khalid A, Alshaya AK, Alanazi SM A. Systemic lupus erythematosus with acute pancreatitis and vasculitic rash following CO ID-19 vaccine: a case report and literature review. Clin Rheumatol 2022;41:1577–82. https://doi.org/10.1007/s10067-022-06097-z.
- [64] Raviv Y, Betesh-Abay B, Valdman-Grii. hpoun Y, Boehm-Cohen L, Kassirer M, Sagy I. First Presentation of Systemic Lupus Ei, hematosus in a 24-Year-Old Male following mRNA COVID-19 Vaccine. Case Rep Rh m.natol n.d. https://doi.org/10.1155/2022/9698138.
- [65] Báez-Negrón L, Vilá L.M. New-Onset Systemic Lupus Erythematosus after mRNA SARS-CoV-2 Vaccinalian. Case Rep Rheumatol 2022;2022:1–4. https://doi.org/10.1155/2022/6436839.
- [66] Lemoine C, Padilla C, Krampe N, Doerfler S, Morgenlander A, Thiel B, et al. Systemic lupus erythematous after Pfizer COVID-19 vaccine: a case report. Clin Rheumatol 2022;41:1597–601. https://doi.org/10.1007/s10067-022-06126-x.
- [67] Khanna U, Oprea Y, Mir A, Halverstam C. New diagnosis of systemic lupus erythematosus after COVID-19 vaccination: A case report and review of literature. JAAD Case Rep 2022;30:30–4. https://doi.org/10.1016/j.jdcr.2022.09.026.
- [68] Ghang B, Kim S, Kim J. Autoimmune rheumatic disease after SARS-CoV-2 vaccination. J Med Virol 2022;94:5618–20. https://doi.org/10.1002/jmv.28092.

- [69] Segal Y, Shoenfeld Y. Vaccine-induced autoimmunity: the role of molecular mimicry and immune crossreaction. Cell Mol Immunol 2018;15:586–94. https://doi.org/10.1038/cmi .2017.151.
- [70] Teijaro JR, Farber DL. COVID-19 vaccines: modes of immune activation and future challenges. Nat Rev Immunol 2021;21:195–7. https://doi.org/10.1038/s41577-021-00526-x.
- [71] Guimarães LE. Vaccines, adjuvants and autoimmunity. Pharmacol Res 2015. https://doi.org/10.1016/j.phrs.2015.08.003.
- [72] Agmon-Levin N, Zafrir Y, Paz Z, Shilton T, Zandman-Goddard C, Shoenfeld Y. Ten cases of systemic lupus erythematosus related to hepatitis B vaccine. Lupus 2009;18:1192–7. https://doi.org/10.1177/0961203309345732.
- [73] Geier DA, Geier MR. Quadrivalent human papillo. avi us vaccine and autoimmune adverse events: a case–control assessment of the vac in 2 adverse event reporting system (VAERS) database. Immunol Res 2017;65:46–54. https://doi.org/10.1007/s12026-016-8815-9.
- [74] Zavala-Miranda MF, González-Ibarra S. Pérez-Arias AA, Uribe-Uribe NO, Mejia-Vilet JM. New-onset systemic lupus erythen atosus beginning as class V lupus nephritis after COVID-19 vaccination. Kidney In * 2021;100:1340–1. https://doi.org/10.1016/j.kint.2021.09.
- [75] Kim HJ. New-onset alas. III lupus nephritis with multi-organ involvement after COVID-19 vaccination. Kia. av I... 2022. https://doi.org/10.1016/j.kint.2022.01.013.
- [76] Nelson MC, Rytting H, Greenbaum LA, Goldberg B. Presentation of SLE after COVID vaccination in a pediatric patient. BMC Rheumatol 2022;6:81. https://doi.org/10.1186/s41927-022-00313-8.
- [77] Rosenberg AZ, Kopp JB. Focal Segmental Glomerulosclerosis. Clin J Am Soc Nephrol 2017;12:502–17. https://doi.org/10.2215/CJN.05960616.
- [78] Jha V, Akal R, Sharma A, Mahapatra D. Post covishield (ChAdOx1 nCoV-19) vaccination: New onset focal segmental glomerulosclerosis resistant to steroid and calcineurin inhibitor. Indian J Nephrol 2022;32:378. https://doi.org/10.4103/ijn.ijn_23_22.

- [79] Dormann H, Knüppel-Ruppert A, Amann K, Erley C. Nephrotic syndrome after vaccination against COVID-19: three new cases from Germany. Dtsch Ärztebl Int 2021. https://doi.org/10.3238/arztebl.m2021.0330.
- [80] Lim CA, Lee HS, Yoon S, Kim EJ, Seo JW, Koo J-R, et al. Focal segmental glomerulosclerosis following the Pfizer-BioNTech COVID-19 vaccine. Kidney Res Clin Pract 2022;41:263–6. https://doi.org/10.23876/j.krcp.21.308.
- [81] Marega A, Pizzolitto S. DE NOVO DOUBLE GLOMERULOPATHY (MEMBRANOUS NEPHROPATHY, MN AND COLLAPSING FOCAL SEGMENTAL GLOMERULOSCLEROSIS, CFSGS) ASSOCI/ FEL TO POSITIVE MYELOPEROXIDASE-O (MPO) ANTIBODY FOLI OW NG PFIZER BIONTECH MRNA VACCINATION COVID 19 n.d. https://doi.org/12/1093/ndt/gfac067.029.
- [82] Sahin U, Muik A, Derhovanessian E, Vogler I, J.ran. LM, Vormehr M, et al. COVID-19 vaccine BNT162b1 elicits human antibody at. J Tl 1 T cell responses. Nature 2020;586:594–9. https://doi.org/10.1038/s41586-020-28-4-7.
- [83] Kim BC, Kim HS, Han KH, Ha. SY, Jo HA. A Case Report of MPO-ANCA-Associated Vasculitis Following Heterolog ws...RNA1273 COVID-19 Booster Vaccination. J Korean Med Sci 2022;37:e204. http://doi.org/10.3346/jkms.2022.37.e204.
- [84] De Fabritiis M, Angelini ML, Fabbrizio B, Cenacchi G, Americo C, Cristino S, et al. Renal Thrombotic Micro nga pathy in Concurrent COVID-19 Vaccination and Infection. Pathogens 2021;10:1045. https://doi.org/10.3390/pathogens10081045.
- [85] Bitzan M, Zieg J. Influenza-associated thrombotic microangiopathies. Pediatr Nephrol 2018;33:2009–25. https://doi.org/10.1007/s00467-017-3783-4.
- [86] Smolen JS, Aletaha D, Barton A, Burmester GR, Emery P, Firestein GS, et al. Rheumatoid arthritis. Nat Rev Dis Primer 2018;4:18001. https://doi.org/10.1038/nrdp.2018.1.
- [87] Yonezawa H, Ohmura S, Ohkubo Y, Miyamoto T. New-onset Seropositive Rheumatoid Arthritis Following COVID-19 Vaccination in a Patient with Seronegative Status. Intern Med 2022;61:3449–52. https://doi.org/10.2169/internalmedicine.0257-22.

- [88] Nahra V, Makandura M, Mattar M, Anthony DD. A Case Series on the COVID-19 Vaccines and Possible Immune-Related Adverse Events: A New Challenge for the Rheumatologists. Cureus 2022. https://doi.org/10.7759/cureus.29660.
- [89] Morikawa MM, Harada M, Kishimoto E, Suzuki K, Nakagawa E, Hiramatsu T, et al. BNT162b2 coronavirus disease-2019 vaccination accelerated rheumatoid arthritis disease activity in chronic eosinophilic pneumonia: A case report. Medicine (Baltimore) 2022;101:e30806. https://doi.org/10.1097/MD.0000000000030806.
- [90] Baimukhamedov C, Makhmudov S, Botabekova A. Seropos. Five rheumatoid arthritis after vaccination against SARS-CoV-2 infection. Int J Rheum Dis 2021;24:1440–1. https://doi.org/10.1111/1756-185X.14220.
- [91] Watanabe T, Minaga K, Hara A, Yoshikawa T, Kamata K, Kudo M. Case Report: New-Onset Rheumatoid Arthritis Following COVID-19 Vacanatan. Front Immunol 2022;13:859926. https://doi.org/10.3389/fimmu.2022.859926
- [92] Ruiz-Irastorza G, Crowther M, Bran h W, Khamashta MA. Antiphospholipid syndrome. The Lancet 2010;376:1498–509. https://doi.org/10.1016/S0140-6736(10)60709-X.
- [93] Moreno-Torres V, Gutiérrez Á Valdenebro M, Ortega A, Cítores M-J, Montero E. Catastrophic antiphosphol'pic' syndrome triggered by mRNA COVID-19 vaccine. Clin Exp Rheumatol 2021. https://ac.iorg/10.55563/clinexprheumatol/s3sbgu.
- [94] Molina-Rios S. Fojas-Martinez R, Estévez-Ramirez GM, Medina YF. Systemic lupus erythematosus and ntiphospholipid syndrome after COVID-19 vaccination. A case report. Mod Rheumatol Case Rep 2023;7:43–6. https://doi.org/10.1093/mrcr/rxac018.
- [95] Sfriso P, Bindoli S, Galozzi P. Adult-Onset Still's Disease: Molecular Pathophysiology and Therapeutic Advances. Drugs 2018;78:1187–95. https://doi.org/10.1007/s40265-018-0956-9.
- [96] Sharabi A, Shiber S, Molad Y. Adult-onset Still's disease following mRNA COVID-19 vaccination. Clin Immunol 2021;233:108878. https://doi.org/10.1016/j.clim.2021.108878.
- [97] Risal U, Subedee A, Pangeni R, Pandey R, Pandey S, Adhikari S, et al. Case Report: Adult Onset Still's Disease after vaccination against Covid-19. Wellcome Open Res 2022;6:333. https://doi.org/10.12688/wellcomeopenres.17345.2.

- [98] Matsuda M, Funakubo Asanuma Y, Yokota K, Sakai S, Yazawa H, Maruyama T, et al. New-onset Adult-onset Still's Disease Following COVID-19 Vaccination: Three Case Reports and a Literature Review. Intern Med 2023;62:299–305. https://doi.org/10.2169/internalmedicine.0590-22.
- [99] Park SY, Lee K-H. Adult-onset Still's Disease after BNT162b2 mRNA COVID-19 Vaccine. J Korean Med Sci 2021;36:e344. https://doi.org/10.3346/jkms.2021.36.e344.
- [100] Weng J, Zhou LL, Hahn T, Shojania K, Dutz J. Adult-Onset Still Disease After ChAdOx1 nCOV-19 Vaccination. J Rheumatol 2023;50:290–1. https://doi.org/10.3899/jrheum.220219.
- [101] Gasparotto M, Bindoli S, Padoan R, Cozzi G, Depascale R, Zan atta E, et al. New onset and flare of rheumatic diseases following COVID-19 vaccination are mild and respond well to treatment: 9-month follow-up data from a single concess cohort. Clin Exp Rheumatol 2021. https://doi.org/10.55563/clinexprheumatol/vx44zn
- [102] Albertino LF, Moulaz IR, Zogheib TF, Va en. ... MZC, Machado KLLL. Adult-onset Still's disease after ChAdOx1 nCoV-19 vac ine: a possible association. Autopsy Case Rep 2022;12:e2021403. https://doi.org/10.4322/acr.2021.403.
- [103] Sweeney A, Tracey G, Garnhan K. Adult-onset Still disease post-adenovirus vector COVID -19 vaccine. Intern Med J 2021;51:2144–5. https://doi.org/10.1111/imj.15563.
- [104] Padiyar S, Kamath N, M, thew J, Chandu AS, Deodhar D, Shastry BA, et al. New-onset Adult-onset Still's discase-like syndrome after ChAdOx1 nCoV-19 vaccination—a case series with r view of literature. Clin Rheumatol 2022;41:1569–75. https://doi.org/10.1007/s10067-022-06065-7.
- [105] Winichakoon P, Chanloung W, Nantsupawat T, Louthrenoo W. Adult-Onset Still's Disease-like Syndrome following COVID-19 Vaccination: A Case Report and Review of the Literature. Vaccines 2022;10:1022. https://doi.org/10.3390/vaccines10071022.
- [106] Leone F, Cerasuolo PG, Bosello SL, Verardi L, Fiori E, Cocciolillo F, et al. Adult-onset Still's disease following COVID-19 vaccination. Lancet Rheumatol 2021;3:e678–80. https://doi.org/10.1016/S2665-9913(21)00218-6.

- [107] Magliulo D, Narayan S, Ue F, Boulougoura A, Badlissi F. Adult-onset Still's disease after mRNA COVID-19 vaccine. Lancet Rheumatol 2021;3:e680–2. https://doi.org/10.1016/S2665 -9913(21)00219-8.
- [108] AlQudari EA, Alabdan LI, Alkhathami AA, Alotaibi MD, Alhamzi HA. Adult-Onset Still's Disease After the ChAdOx1 nCoV-19 Vaccine. Cureus 2022. https://doi.org/10.7759/ cureus.21279.
- [109] Baicus C, Delcea C, Pinte L, Dan GA. Hyper-inflammation after COVID-19 mARN vaccination: at the crossroads of multisystem inflammatory documents and adult-onset Still's disease. Does terminology matter? Rom J Intern Med 2022;60:3–5. https://doi.org/10.2478/rjim-2021-0035.
- [110] Chua X-H, Lin W-L, Lee Y-T. Adult-Onset Ctill's Disease following Coronavirus 2 (SARS-CoV-2) Vaccination: A Case Report V. ccines 2022;10:1687. https://doi.org/10. 3390/vaccines10101687.
- [111] Kitching AR, Anders H-J, Basu N, Brou ver E, Gordon J, Jayne DR, et al. ANCA-associated vasculitis. Nat Rev Dis Primer 2020-6.71. https://doi.org/10.1038/s41572-020-0204-y.
- [112] Yadav R, Shah S, Chhetri S. ANCA-associated vasculitis following Johnson and Johnson COVID-19 vaccine. Ann Mari Surg 2022;79:104123. https://doi.org/10.1016/j.amsu.2022. 104123.
- [113] Suzuki M, Sekig chi Y, Sasaki M, Inaba S, Oyama S, Inoue Y, et al. Antineutrophil Cytoplasmic Antibody-associated Vasculitis after COVID-19 Vaccination with Pfizer-BioNTech. Intern Med 2022;61:2925–9. https://doi.org/10.2169/internalmedicine.9807-22.
- [114] Kim BC, Kim HS, Han KH, Han SY, Jo HA. A Case Report of MPO-ANCA-Associated Vasculitis Following Heterologous mRNA1273 COVID-19 Booster Vaccination. J Korean Med Sci 2022;37:e204. https://doi.org/10.3346/jkms.2022.37.e204.
- [115] Al-Yafeai Z, Horn BJM, Terraccaine W, Jose A, Krishnan P. A Case of Antineutrophil Cytoplasmic Antibodies (ANCA)-Associated Vasculitis Post COVID-19 Vaccination 2022.

- [116] Uddin K, Mohamed KH, Agboola AA, Naqvi WA, Hussaini H, Mohamed AS, et al. Antineutrophil Cytoplasmic Antibody (ANCA)-Associated Renal Vasculitis Following COVID-19 Vaccination: A Case Report and Literature Review. Cureus 2022. https://doi.org/10.7759/cureus.30206.
- [117] Shakoor MT, Birkenbach MP, Lynch M. ANCA-Associated Vasculitis Following Pfizer-BioNTech COVID-19 Vaccine. Am J Kidney Dis 2021;78:611–3. https://doi.org/10.1053/j.ajkd.2021.06.016.
- [118] Sekar A, Campbell R, Tabbara J, Rastogi P. ANCA glomer, Unephritis after the Moderna COVID-19 vaccination. Kidney Int 2021;100:473–4. https://oi.o.g/10.1016/j.kint.2021. 05.017.
- [119] Ma Y, Huang T, Xu G. ANCA-associated vascu¹ tis 1 llowing the CoronaVac vaccination. Ther Adv Chronic Dis 2022;13:204062232211257. https://doi.org/10.1177/204062232211 25708.
- [120] Villa M, Díaz-Crespo F, Pérez de Jose. Verdalles Ú, Verde E, Almeida Ruiz F, et al. A case of ANCA-associated vasculitis efter AZD1222 (Oxford–AstraZeneca) SARS-CoV-2 vaccination: casualty or causality Kidney Int 2021;100:937–8. https://doi.org/10.1016/j.kint.2021.07.026.
- [121] Christodoulou M Jaulin F, Chalkidis G, Lioulios G, Nikolaidou C, Badis K, et al. ANCA-Associated Vasculitis May Result as a Complication to Both SARS-CoV-2 Infection and Vaccination. Life 2022;12:1072. https://doi.org/10.3390/life12071072.
- [122] Prabhahar A, Naidu GSRSNK, Chauhan P, Sekar A, Sharma A, Sharma A, et al. ANCA-associated vasculitis following ChAdOx1 nCoV19 vaccination: case-based review. Rheumatol Int 2022;42:749–58. https://doi.org/10.1007/s00296-021-05069-x.
- [123] Baier E, Olgemöller U, Biggemann L, Buck C, Tampe B. Dual-Positive MPO- and PR3-ANCA-Associated Vasculitis Following SARS-CoV-2 mRNA Booster Vaccination: A Case Report and Systematic Review. Vaccines 2022;10:653. https://doi.org/10.3390/ vaccines10050653.

- [124] Obata S, Hidaka S, Yamano M, Yanai M, Ishioka K, Kobayashi S. MPO-ANCA-associated vasculitis after the Pfizer/BioNTech SARS-CoV-2 vaccination. Clin Kidney J 2022;15:357–9. https://doi.org/10.1093/ckj/sfab181.
- [125] Feghali EJ, Zafar M, Abid S, Santoriello D, Mehta S. De-Novo Antineutrophil Cytoplasmic Antibody-Associated Vasculitis Following the mRNA-1273 (Moderna) Vaccine for COVID-19. Cureus 2021. https://doi.org/10.7759/cureus.19616.
- [126] Dube GK, Benvenuto LJ, Batal I. Antineutrophil Cytoplasmic Autoantibody–Associated Glomerulonephritis Following the Pfizer-BioNTech COVID 19 Vaccine. Kidney Int Rep 2021;6:3087–9. https://doi.org/10.1016/j.ekir.2021.08.012.
- [127] Takenaka T, Matsuzaki M, Fujiwara S, Hayashid, M Suyama H, Kawamoto M. Myeloperoxidase anti-neutrophil cytoplasmic anti-neutrophy positive optic perineuritis after mRNA coronavirus disease-19 vaccine. QJr. Int J Med 2021;114:737–8. https://doi.org/10.1093/qjmed/hcab227.
- [128] Anderegg MA, Liu M, Saganas / Montani M, Vogt B, Huynh-Do U, et al. De novo vasculitis after mRNA-1275 (Moderna) vaccination. Kidney Int 2021;100:474–6. https://doi.org/10.1016/j.kint.2021/35.016.
- [129] So D, Min K-W, Jung WY, Yan S-W, Yu M-Y. Microscopic Polyangiitis Following mRNA COVID-19 Vaccination: A Case Report. J Korean Med Sci 2022;37:e154. https://doi.org/1/1.35-5/jkms.2022.37.e154.
- [130] Lazarewicz K, Wat on P. Giant cell arteritis. BMJ 2019:11964. https://doi.org/10.1136/bmj.11964.
- [131] Cadiou S, Perdriger A, Ardois S, Albert J-D, Berthoud O, Lescoat A, et al. SARS-CoV-2, polymyalgia rheumatica and giant cell arteritis: COVID-19 vaccine shot as a trigger? Comment on: "Can SARS-CoV-2 trigger relapse of polymyalgia rheumatica?" by Manzo et al. Joint Bone Spine 2021;88:105150. Joint Bone Spine 2022;89:105282. https://doi.org/10.1016/j.jbspin.2021.105282.

- [132] Sauret A, Stievenart J, Smets P, Olagne L, Guelon B, Aumaître O, et al. Case of Giant Cell Arteritis After SARS-CoV-2 Vaccination: A Particular Phenotype? J Rheumatol 2022;49:120.1-120. https://doi.org/10.3899/jrheum.210724.
- [133] Gambichler T, Krogias C, Tischoff I, Tannapfel A, Gold R, Susok L. Bilateral giant cell arteritis with skin necrosis following SARS-CoV-2 vaccination. Br J Dermatol 2022;186. https://doi.org/10.1111/bjd.20824.
- [134] Mejren A, Sørensen C, Gormsen L, Tougaard R, Nielsen B. Large-vessel giant cell arteritis after COVID-19 vaccine. Scand J Rheumatol 2022;51:154–5. https://doi.org/10.1080/03009742.2021.1961401.
- [135] Anzola AM, Trives L, Martínez-Barrio J, Pinilla B, Álver-Gracia JM, Molina-Collada J. New-onset giant cell arteritis following COVID-19 n RNA (BioNTech/Pfizer) vaccine: a double-edged sword? Clin Rheumatol 2022;41:1623–5. https://doi.org/10.1007/s10067-021-06041-7.
- [136] Mungmungpuntipantip R, Wiwanitki COVID-19 vaccination and large-vessel giant cell arteritis. Scand J Rheumatol 2022, 51:329–329. https://doi.org/10.1080/03009742.2021 .1995985.
- [137] Ramos-Casals M, Seinz de-la-Maza M, Muxí A. COVID-19 vaccination unveiling subclinical Sjögren's syndrome. Clin Exp Rheumatol 2021;39:228–9. https://doi.org/10.25363/clinexprheumatol/u1v6z1.
- [138] Tagini F, Carrel L, Fallet B, Gachoud D, Ribi C, Monti M. Behçet's-like adverse event or inaugural Behçet's disease after SARS-CoV-2 mRNA-1273 vaccination? Rheumatology 2022;61:e112–3. https://doi.org/10.1093/rheumatology/keab751.
- [139] Mieli-Vergani G, Vergani D, Czaja AJ, Manns MP, Krawitt EL, Vierling JM, et al. Autoimmune hepatitis. Nat Rev Dis Primer 2018;4:18017. https://doi.org/10.1038/nrdp .2018.17.

- [140] Bril F, Al Diffalha S, Dean M, Fettig DM. Autoimmune hepatitis developing after coronavirus disease 2019 (COVID-19) vaccine: Causality or casualty? J Hepatol 2021;75:222–4. https://doi.org/10.1016/j.jhep.2021.04.003.
- [141] Tiniakos DG, Brain JG, Bury YA. Role of Histopathology in Autoimmune Hepatitis. Dig Dis 2015;33:53–64. https://doi.org/10.1159/000440747.
- [142] Hartl J, Miquel R, Zachou K, Wong G-W, Asghar A, Pape S, et al. Features and outcome of AIH patients without elevation of IgG. JHEP Rep 2020;2:100094. https://doi.org/10.1016/j.jhepr.2020.100094.
- [143] Rocco A, Sgamato C, Compare D, Nardone G. A toin mune hepatitis following SARS-CoV-2 vaccine: May not be a casuality. J Hepatol 2021;75:728–9. https://doi.org/10.1016/j.jhep.2021.05.038.
- [144] Goulas A, Kafiri G, Kranidioti H, Manolakopoulos S. A typical autoimmune hepatitis (AIH) case following Covid-19 mRNA vaccina. More than a coincidence? Liver Int 2022;42:254–5. https://doi.org/10. 111 riv.15092.
- [145] Ghielmetti M, Schaufelberger HL Mieli-Vergani G, Cerny A, Dayer E, Vergani D, et al. Acute autoimmune-like hepatics with atypical anti-mitochondrial antibody after mRNA COVID-19 vaccination: A novel clinical entity? J Autoimmun 2021;123:102706. https://doi.org/10.1016/j.iaut.2021.102706.
- [146] Pinazo-Bandera J. I, H. rnández-Albújar A, García-Salguero AI, Arranz-Salas I, Andrade RJ, Robles-Díaz M. Acute hepatitis with autoimmune features after COVID-19 vaccine: coincidence or vaccine-induced phenomenon? Gastroenterol Rep 2022;10:goac014. https://doi.org/10.1093/gastro/goac014.
- [147] Rela M, Jothimani D, Vij M, Rajakumar A, Rammohan A. Auto-immune hepatitis following COVID vaccination. J Autoimmun 2021;123:102688. https://doi.org/10.1016/j.jaut.2021. 102688.
- [148] Shahrani S, Sooi CY, Hilmi IN, Mahadeva S. Autoimmune hepatitis (AIH) following coronavirus (COVID -19) vaccine—No longer exclusive to mRNA vaccine? Liver Int 2022;42:2344–5. https://doi.org/10.1111/liv.15350.

- [149] Garrido I, Lopes S, Simões MS, Liberal R, Lopes J, Carneiro F, et al. Autoimmune hepatitis after COVID-19 vaccine more than a coincidence. J Autoimmun 2021;125:102741. https://doi.org/10.1016/j.jaut.2021.102741.
- [150] Avci E, Abasiyanik F. Autoimmune hepatitis after SARS-CoV-2 vaccine: New-onset or flare-up? J Autoimmun 2021;125:102745. https://doi.org/10.1016/j.jaut.2021.102745.
- [151] Erard D, Villeret F, Lavrut P-M, Dumortier J. Autoimmune hepatitis developing after COVID 19 vaccine: Presumed guilty? Clin Res Hepatol Gastroenterol 2022;46:101841. https://doi.org/10.1016/j.clinre.2021.101841.
- [152] Clayton-Chubb D, Schneider D, Freeman E, Kemp W, Ro verts SK. Autoimmune hepatitis developing after the ChAdOx1 nCoV-19 (Oxford Astr Zeneca) vaccine. J Hepatol 2021;75:1249–50. https://doi.org/10.1016/j.jhep.?uz.1 00.014.
- [153] Izagirre A, Arzallus T, Garmendia M, Torrente S, Castiella A, Zapata EM. Autoimmune hepatitis following COVID-19 varcination. J Autoimmun 2022;132:102874. https://doi.org/10.1016/j.jaut.2022 '02'.74.
- [154] Tan CK, Wong YJ, Wang LM, Ang TL, Kumar R. Autoimmune hepatitis following COVID-19 vaccination: True (av sality or mere association? J Hepatol 2021;75:1250–2. https://doi.org/10.1016/j.jn. p.2021.06.009.
- [155] Kang SH, Kim MY, Cho MY, Baik SK. Autoimmune Hepatitis Following Vaccination for SARS-Cov-? in Kora: Coincidence or Autoimmunity? J Korean Med Sci 2022;37:e116. https://doi.org/10/3346/jkms.2022.37.e116.
- [156] Fimiano F, D'Amato D, Gambella A, Marzano A, Saracco GM, Morgando A. Autoimmune hepatitis or drug-induced autoimmune hepatitis following Covid-19 vaccination? Liver Int 2022;42:1204–5. https://doi.org/10.1111/liv.15224.
- [157] Mekritthikrai K, Jaru-Ampornpan P, Komolmit P, Thanapirom K. Autoimmune Hepatitis Triggered by COVID-19 Vaccine: The First Case From Inactivated Vaccine. ACG Case Rep J 2022;9:e00811. https://doi.org/10.14309/crj.0000000000000811.
- [158] Vuille-Lessard É, Montani M, Bosch J, Semmo N. Autoimmune hepatitis triggered by SARS-CoV-2 vaccination. J Autoimmun 2021;123:102710. https://doi.org/10.1016/j.jaut

.2021.102710.

- [159] Hasegawa N, Matsuoka R, Ishikawa N, Endo M, Terasaki M, Seo E, et al. Autoimmune hepatitis with history of HCV treatment triggered by COVID-19 vaccination: case report and literature review. Clin J Gastroenterol 2022;15:791–5. https://doi.org/10.1007/s12328 -022-01654-0.
- [160] Camacho-Domínguez L, Rodríguez Y, Polo F, Restrepo Gutierrez JC, Zapata E, Rojas M, et al. COVID-19 vaccine and autoimmunity. A new case of autoimmune hepatitis and review of the literature. J Transl Autoimmun 2022;5:100140. https://c.vi.org/10.1016/j.jtauto.2022.100140.
- [161] Mathew M, John SB, Sebastian J, Ravi MD. COV D-19 vaccine triggered autoimmune hepatitis: case report. Eur J Hosp Ph rm 2022:ejhpharm-2022-003485. https://doi.org/10.1136/ejhpharm-2022-003465.
- [162] Ghorbani H, Rouhi T, Vosough Z, Shc'. '-sn.' rvani J. Drug-induced hepatitis after Sinopharm COVID-19 vaccination: A case stu v of a 62-year-old patient. Int J Surg Case Rep 2022;93:106926. https://doi.org/10.1016/j.ijscr.2022.106926.
- [163] Zin Tun GS, Gleeson D, A' Joudeh A, Dube A. Immune-mediated hepatitis with the Moderna vaccine, no longer a coincidence but confirmed. J Hepatol 2022;76:747–9. https://doi.org/10.1016/j_hep.2021.09.031.
- [164] Palla P, Vergac's C, Sakellariou S, Androutsakos T. Letter to the editor: Autoimmune hepatitis after COVID-19 vaccination: A rare adverse effect? Hepatology 2022;75:489–90. https://doi.org/10.1002/hep.32156.
- [165] Ferronato M, Lenzi M, Muratori L. Liver injury with autoimmune features after vaccination against SARS-CoV-2: The verdict is still open. Eur J Intern Med 2022:S095362052200351X. https://doi.org/10.1016/j.ejim.2022.09.029.
- [166] Zhou T, Fronhoffs F, Dold L, Strassburg CP, Weismüller TJ. New-onset autoimmune hepatitis following mRNA COVID-19 vaccination in a 36-year-old woman with primary

- sclerosing cholangitis should we be more vigilant? J Hepatol 2022;76:218–20. https://doi.org/10.1016/j.jhep.2021.08.006.
- [167] López Romero-Salazar F, Veras Lista M, Gómez-Domínguez E, Ibarrola-Andrés C, Muñoz Gómez R, Fernández Vázquez I. SARS-CoV-2 vaccine, a new autoimmune hepatitis trigger? Rev Esp Enfermedades Dig 2022. https://doi.org/10.17235/reed.2022.8820/2022.
- [168] McShane C, Kiat C, Rigby J, Crosbie Ó. The mRNA COVID-19 vaccine A rare trigger of autoimmune hepatitis? J Hepatol 2021;75:1252–4. https://doi.org/10.1016/j.jhep.2021.06.
- [169] Vojdani A, Kharrazian D. Potential antigenic cross-reactivity oetween SARS-CoV-2 and human tissue with a possible link to an increase in auximume diseases. Clin Immunol 2020;217:108480. https://doi.org/10.1016/j.clim/026/108480.
- [170] Muratori P, Serio I, Lalanne C, Lenzi M Development of autoimmune hepatitis after influenza vaccination; trigger or killer? Clin Res Hepatol Gastroenterol 2019;43:e95–6. https://doi.org/10.1016/j.clinre.2012/02.007.
- [171] Pardi N, Hogan MJ, Porter FW, Wellsman D. mRNA vaccines a new era in vaccinology.

 Nat Rev Drug Discov 2018:17:16.–79. https://doi.org/10.1038/nrd.2017.243.
- [172] Talotta R. Do COVID-1> RNA-based vaccines put at risk of immune-mediated diseases? In reply to "potential a, 'ige nic cross-reactivity between SARS-CoV-2 and human tissue with a possible li, b to an increase in autoimmune diseases." Clin Immunol 2021;224:108665. https://doi.org/10.1016/j.clim.2021.108665.
- [173] Teijaro JR, Farber DL. COVID-19 vaccines: modes of immune activation and future challenges. Nat Rev Immunol 2021;21:195–7. https://doi.org/10.1038/s41577-021-00526 -x.
- [174] Syed FZ. Type 1 Diabetes Mellitus. Ann Intern Med 2022;175:ITC33–48. https://doi.org/10.7326/AITC202203150.

- [175] Patrizio A, Ferrari SM, Antonelli A, Fallahi P. A case of Graves' disease and type 1 diabetes mellitus following SARS-CoV-2 vaccination. J Autoimmun 2021;125:102738. https://doi.org/10.1016/j.jaut.2021.102738.
- [176] Tang X, He B, Liu Z, Zhou Z, Li X. Fulminant type 1 diabetes after COVID-19 vaccination. Diabetes Metab 2022;48:101324. https://doi.org/10.1016/j.diabet.2022.101324.
- [177] Sato T, Kodama S, Kaneko K, Imai J, Katagiri H. Type 1 Diabetes Mellitus Associated with Nivolumab after Second SARS-CoV-2 Vaccination, Japan. Emerg Infect Dis 2022;28:1518–20. https://doi.org/10.3201/eid2807.220127.
- [178] Yano M, Morioka T, Natsuki Y, Sasaki K, Kakutani Y, Chi A, et al. New-onset Type 1

 Diabetes after COVID-19 mRNA Vaccination Intern Med 2022;61:1197–200.

 https://doi.org/10.2169/internalmedicine.9004-21
- [179] Moon H, Suh S, Park MK. Adult-Onset Type 1 Diabetes Development Following COVID-19 mRNA Vaccination. J Korea Mc 1 sci 2023;38:e12. https://doi.org/10.3346/jkms.2023.38.e12.
- [180] Sakurai K, Narita D, Saito N, Uenc T, Sato R, Niitsuma S, et al. Type 1 diabetes mellitus following COVID-19 RNA-based vaccine. J Diabetes Investig 2022;13:1290–2. https://doi.org/10.1111/jdj 13761.
- [181] Sasaki H, Itoh A, Wa, mabe Y, Nakajima Y, Saisho Y, Irie J, et al. Newly developed type 1 diabetes after for may rus disease 2019 vaccination: A case report. J Diabetes Investig 2022;13:1105–8. https://doi.org/10.1111/jdi.13757.
- [182] Aydoğan Bİ, Ünlütürk U, Cesur M. Type 1 diabetes mellitus following SARS-CoV-2 mRNA vaccination. Endocrine 2022;78:42–6. https://doi.org/10.1007/s12020-022-03130-8.
- [183] Bleve E, Venditti V, Lenzi A, Morano S, Filardi T. COVID-19 vaccine and autoimmune diabetes in adults: report of two cases. J Endocrinol Invest 2022;45:1269–70. https://doi.org/10.1007/s40618-022-01796-5.
- [184] Brodsky RA. Warm Autoimmune Hemolytic Anemia. N Engl J Med 2019;381:647–54. https://doi.org/10.1056/NEJMcp1900554.

- [185] De Bruyne S, Van Landeghem S, Schauwvlieghe A, Noens L. Life-threatening autoimmune hemolytic anemia following mRNA COVID-19 vaccination: don't be too prudent with the red gold. Clin Chem Lab Med CCLM 2022;60:e125–8. https://doi.org/10.1515/cclm-2022 -0118.
- [186] Jaydev F, Kumar V, Khatri J, Shahani S, Beganovic S. A Case of Autoimmune Hemolytic Anemia after the First Dose of COVID-19 mRNA-1273 Vaccine with Undetected Pernicious Anemia. Case Rep Hematol 2022;2022:1–5. https://doi.org/10.1155/2022/2036460.
- [187] Fatima Z, Reece BRA, Moore JS, Means RT. Autoimmune He Polytic Anemia After mRNA COVID Vaccine. J Investig Med High Impact Case 1 ep / .022;10:232470962110732. https://doi.org/10.1177/23247096211073258.
- [188] Murdych TM. A case of severe autoimmune hemelytic anemia after a receipt of a first dose of SARS-CoV-2 vaccine. Int J Lab Hematol 2022;44. https://doi.org/10.1111/ijlh.13653.
- [189] Gadi SRV, Brunker PAR, Al-Samkari H, C. kes DB, Saff RR, Lo J, et al. Severe autoimmune hemolytic anemia following receip. SARS-CoV -2 mRNA vaccine. Transfusion (Paris) 2021;61:3267–71. https://doi.org/10.1111/trf.16672.
- [190] Abasszade JH, La PBD, Shaln and Jine E, Nalpantidis A, Curtin N, Grigoriadis G, et al. Severe autoimmune haemolytic anaemia following SARS-CoV-2 vaccination in patients with treatment naïve B-call a coplasms: a case series. Pathology (Phila) 2022;54:802–5. https://doi.org/10.1016/pathol.2022.07.002.
- [192] Pavord S, Scully M, Hunt BJ, Lester W, Bagot C, Craven B, et al. Clinical Features of Vaccine-Induced Immune Thrombocytopenia and Thrombosis. N Engl J Med 2021;385:1680–9. https://doi.org/10.1056/NEJMoa2109908.
- [193] Fichadiya H, Singh V, Almeligy A, Shah A, Fichadiya H. AN INTERESTING CASE OF MYOCARDITIS IN A 60 YEAR OLD MALE FOLLOWING ADMINISTRATION OF

- FIRST DOSE OF COVID 19 MRNA VACCINE. J Am Coll Cardiol 2022;79:2377. https://doi.org/10.1016/S0735-1097(22)03368-X.
- [194] May Lee M, Bertolani M, Pierobon E, Lotti T, Feliciani C, Satolli F. Alopecia areata following COVID -19 vaccination: vaccine-induced autoimmunity? Int J Dermatol 2022;61:634–5. https://doi.org/10.1111/ijd.16113.
- [195] Caron P. Autoimmune and inflammatory thyroid diseases following vaccination with SARS-CoV-2 vaccines: from etiopathogenesis to clinical management. Endocrine 2022;78:406–17. https://doi.org/10.1007/s12020-022-03118
- [196] McKean N, Chircop C. Guillain-Barré syndrome after CC VID 19 vaccination. BMJ Case Rep 2021;14:e244125. https://doi.org/10.1136/bcr-202.-24/125.
- [197] Kanduc D, Shoenfeld Y. Molecular mimicry between 3ARS-CoV-2 spike glycoprotein and mammalian proteomes: implications for the vaccine. Immunol Res 2020;68:310–3. https://doi.org/10.1007/s12026-020-09152-6.
- [198] Israeli E, Agmon-Levin N, Blank M Shoenfeld Y. Adjuvants and autoimmunity. Lupus 2009;18:1217–25. https://doi.org/10.1177/0961203309345724.
- [199] Agmon-Levin N, Paz Z, Jerae. 3, Shoenfeld Y. Vaccines and autoimmunity. Nat Rev Rheumatol 2009;5:648-52. https://doi.org/10.1038/nrrheum.2009.196.
- [200] Gavin AL, Hoebe K, Drong B, Ota T, Martin C, Beutler B, et al. Adjuvant-Enhanced Antibody Kispinses, in the Absence of Toll-Like Receptor Signaling. Science 2006;314:1936 °. https://doi.org/10.1126/science.1135299.
- [201] Perricone C, Colafrancesco S, Mazor RD, Soriano A, Agmon-Levin N, Shoenfeld Y. Autoimmune/inflammatory syndrome induced by adjuvants (ASIA) 2013: Unveiling the pathogenic, clinical and diagnostic aspects. J Autoimmun 2013;47:1–16. https://doi.org/10.1016/j.jaut.2013.10.004.
- [202] Pacheco Y, Acosta-Ampudia Y, Monsalve DM, Chang C, Gershwin ME, Anaya J-M. Bystander activation and autoimmunity. J Autoimmun 2019;103:102301. https://doi.org/10.1016/j.jaut.2019.06.012.

- [203] Kim T-S, Shin E-C. The activation of bystander CD8+ T cells and their roles in viral infection. Exp Mol Med 2019;51:1–9. https://doi.org/10.1038/s12276-019-0316-1.
- [204] Tough DF, Borrow P, Sprent J. Induction of Bystander T Cell Proliferation by Viruses and Type I Interferon in Vivo. Science 1996;272:1947–50. https://doi.org/10.1126/science.272. 5270.1947.
- [205] Boyman O. Bystander activation of CD4 + T cells: HIGHLIGHTS. Eur J Immunol 2010;40:936–9. https://doi.org/10.1002/eji.201040466.
- [206] Powell AM, Black MM. Epitope spreading: protection from pathogens, but propagation of autoimmunity?: Epitope spreading. Clin Experimental 2001;26:427–33. https://doi.org/10.1046/j.1365-2230.2001.00852.x.
- [207] Cornaby C, Gibbons L, Mayhew V, Sloan CS, Walling A, Poole BD. B cell epitope spreading: Mechanisms and contribution '5 autoimmune diseases. Immunol Lett 2015;163:56–68. https://doi.org/10.1016/j.im.'et.2014.11.001.
- [208] Dörner T, Giesecke C, Lipsky PE. Mech, nisms of B cell autoimmunity in SLE. Arthritis Res Ther 2011;13:243. https://doi.org/10.1186/ar3433.
- [209] Shen X. Boosting immunit, to Omicron. Nat Med 2022;28:445–6. https://doi.org/10.1038/s41591-022-01727-0
- [210] Vogel L. An early 'ook at Omicron. Can Med Assoc J 2022;194:E58–E58. https://doi.org/ 10.1503/cmaj.1075982.
- [211] Li M, Wang H, Tian L, Pang Z, Yang Q, Huang T, et al. COVID-19 vaccine development: milestones, lessons and prospects. Signal Transduct Target Ther 2022;7:146. https://doi.org/10.1038/s41392-022-00996-y.



Declaration of interest

The authors declare that they have no known competing financial interests or personal relationships that could have appeared to influence the work reported in this paper.



Highlights

- **1.** Despite vaccination against COVID-19 is effective in reducing disease severity and mortality, COVID-19 Vaccines may cause rare autoimmune diseases.
- **2.** Whether there is a causal relationship between COVID-19 vaccination and these autoimmune phenomena needs to be further explored.
- **3.** These autoimmune phenomena may be induced by vaccines through some mechanisms, such as molecular mimicry, bystander activation, adjuvants.
- **4.** We believe that the benefits of COVID-19 vaccination for routweigh the potential risks and encourage global vaccination for COVID-19.